



Introduction to Anatomy

1st year Medical Students

2025-2026

Second Semester

Dr. Abedallah Hamida, MBBS, PhD

Department of Anatomy-School of Medicine

The University of Jordan

a_hamida@ju.edu.jo



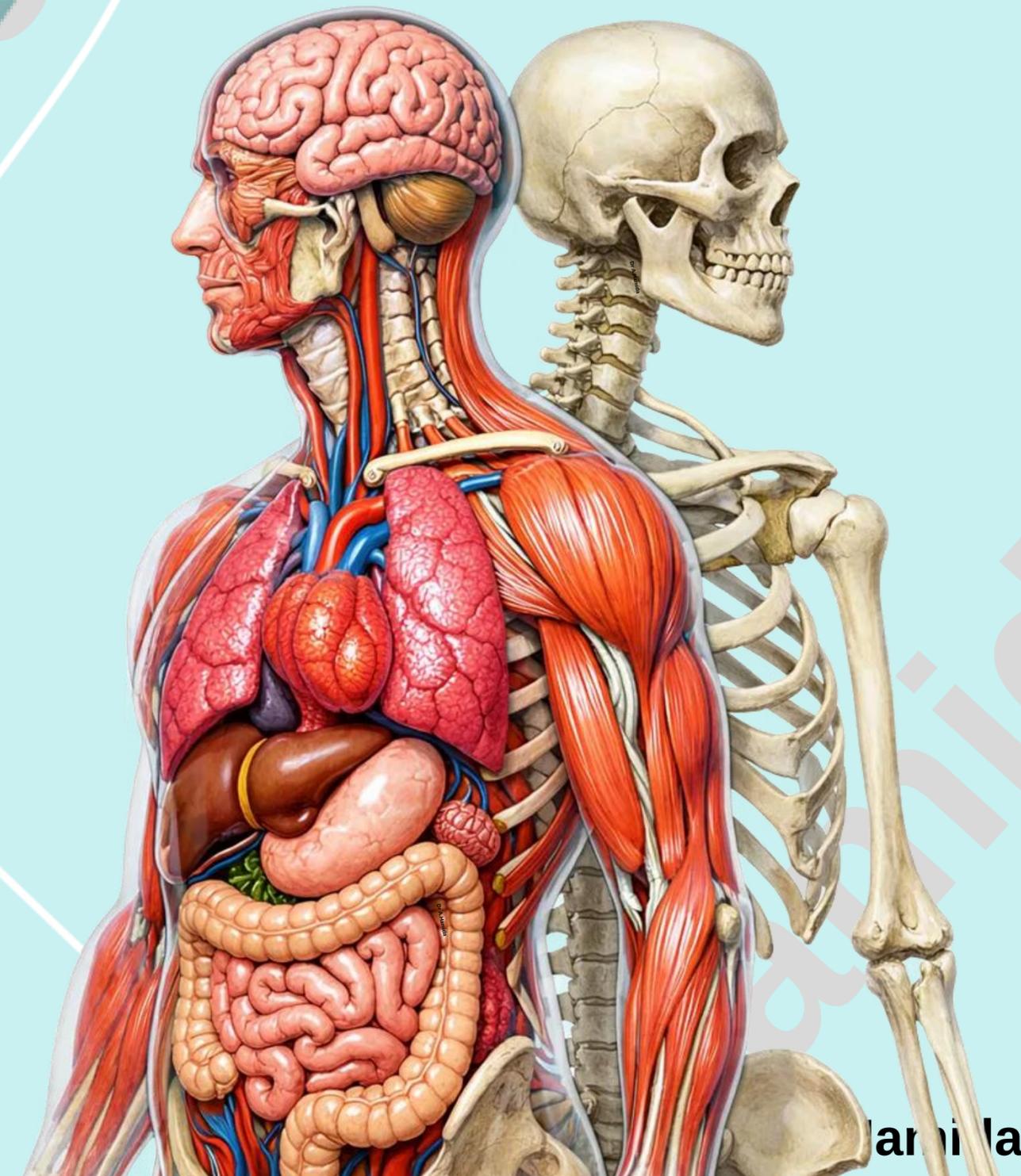

Hamida

What is **Anatomy**?

Greek

UP

Cut

Cut up = Process of Cutting = Dissection



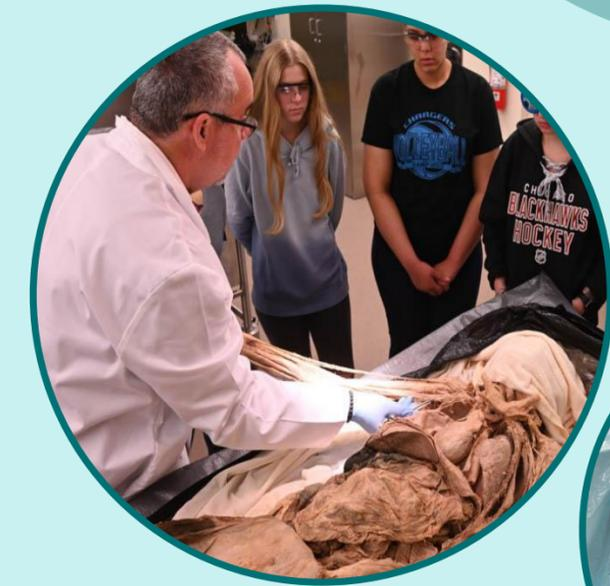

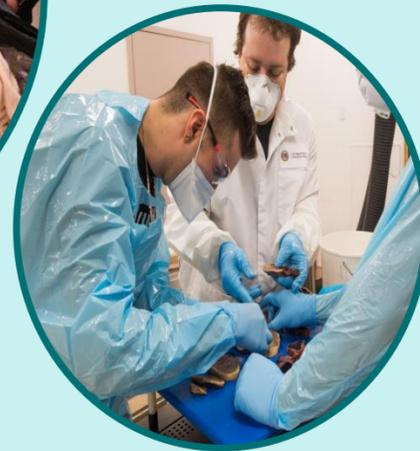

**is the science of body structures
and the relationships among them**

Why We Learn **Anatomy**?



Foundation of Medical Science

Provides the basic knowledge required to understand function (physiology), disease (pathology), or treatment (pharmacology, surgery).



Language of Medical Science

Gives the terms, locations, and structures that all healthcare professionals use, so you can communicate clearly about conditions and treatments.

Subdivisions of Anatomy?



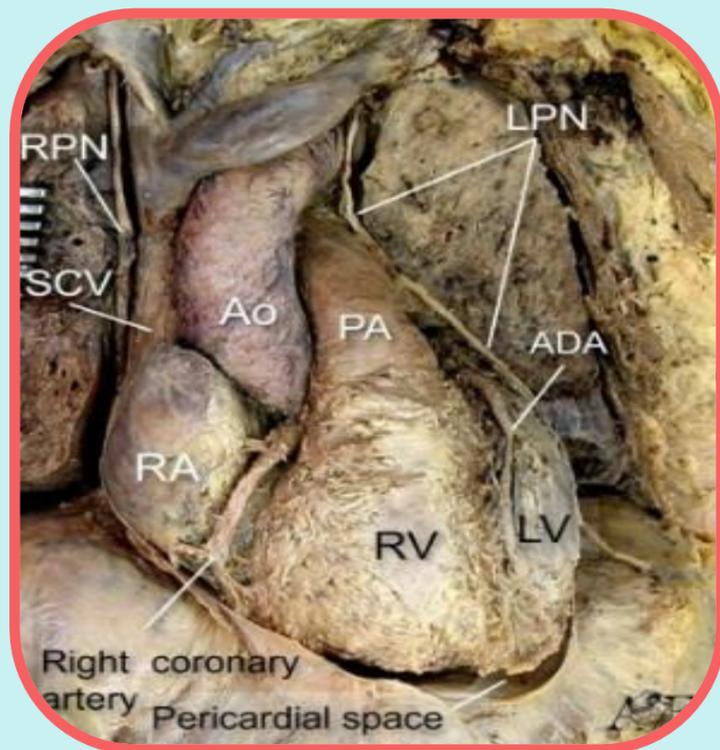

Macroscopic Anatomy (Gross Anatomy)

Study of the larger structures of the body in cadavers through dissection and direct observation with the naked eye.



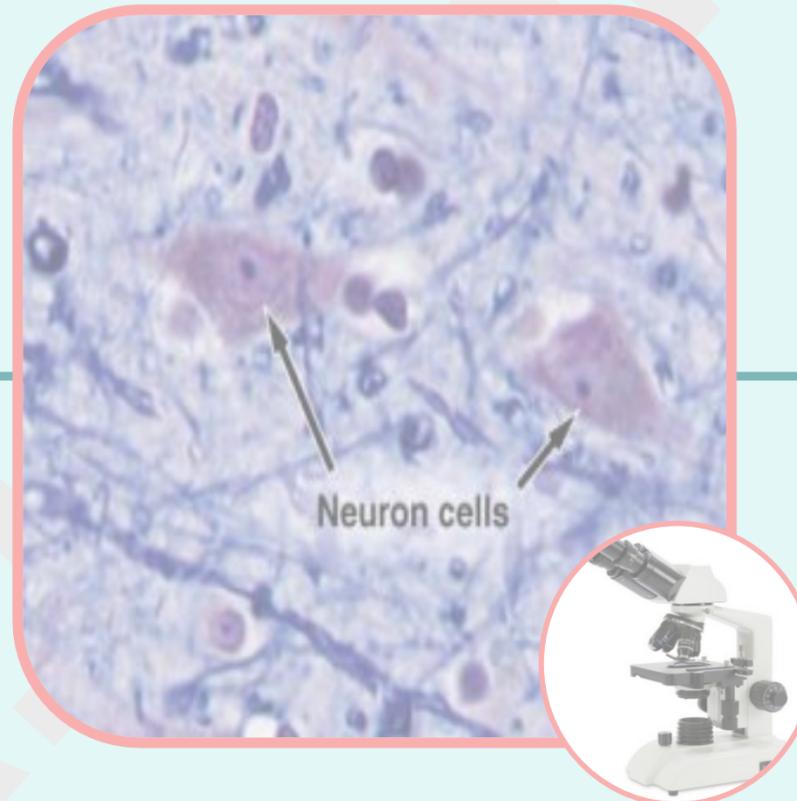

Microscopic Anatomy (Histology)

Study of body structures that cannot be seen with the naked eye (only with the use of a microscope).



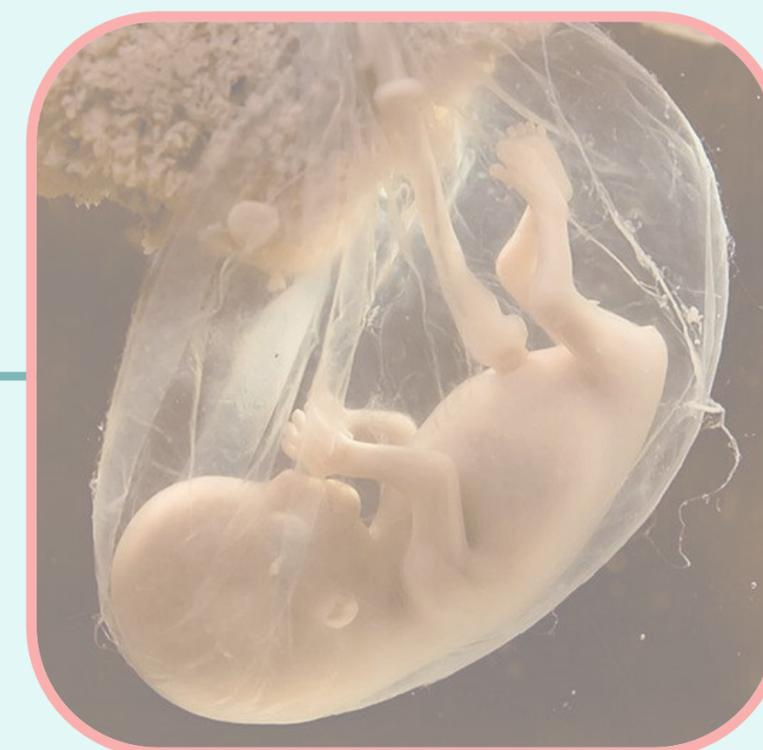

Developmental Anatomy (Embryology)

Study of the intrauterine development of an individual, from fertilization to birth.

Gross Anatomy

Gross anatomy is studied through two primary methods:



1 Regional Anatomy

All the structures in a particular region of the body are studied at the same time.

(deals with several systems located in a particular region of the body)



2 Systemic Anatomy

All the structures/organs forming a particular system are studied together at the same time.

Body Regions

➤ Principal regions of the body:

1. Head.
2. Neck.
3. Trunk:
 - (i) Thorax (chest)
 - (ii) Abdomen
 - (iii) Pelvis
 - (iv) Back
4. Upper Limb/Extremity.
5. Lower Limb/Extremity.



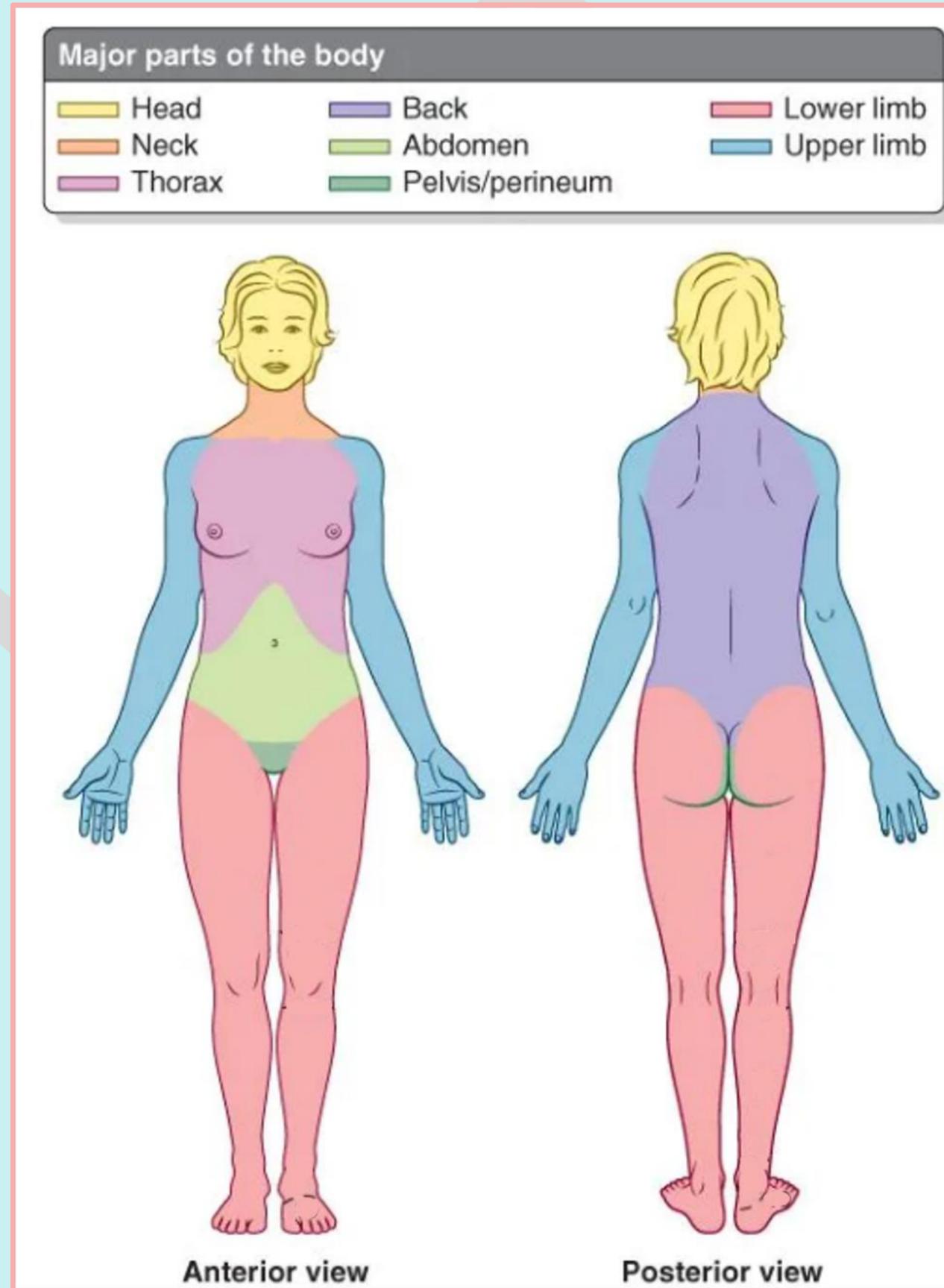

Body Systems

Principal Systems of the body:

1. Skeletal System.
2. Cardiovascular System.
3. Lymphatic System.
4. Nervous System.
5. Muscular System.
6. Respiratory System.
7. Digestive System.
8. Urinary System.
9. Endocrine System.
10. Reproductive System.
11. Integumentary System.



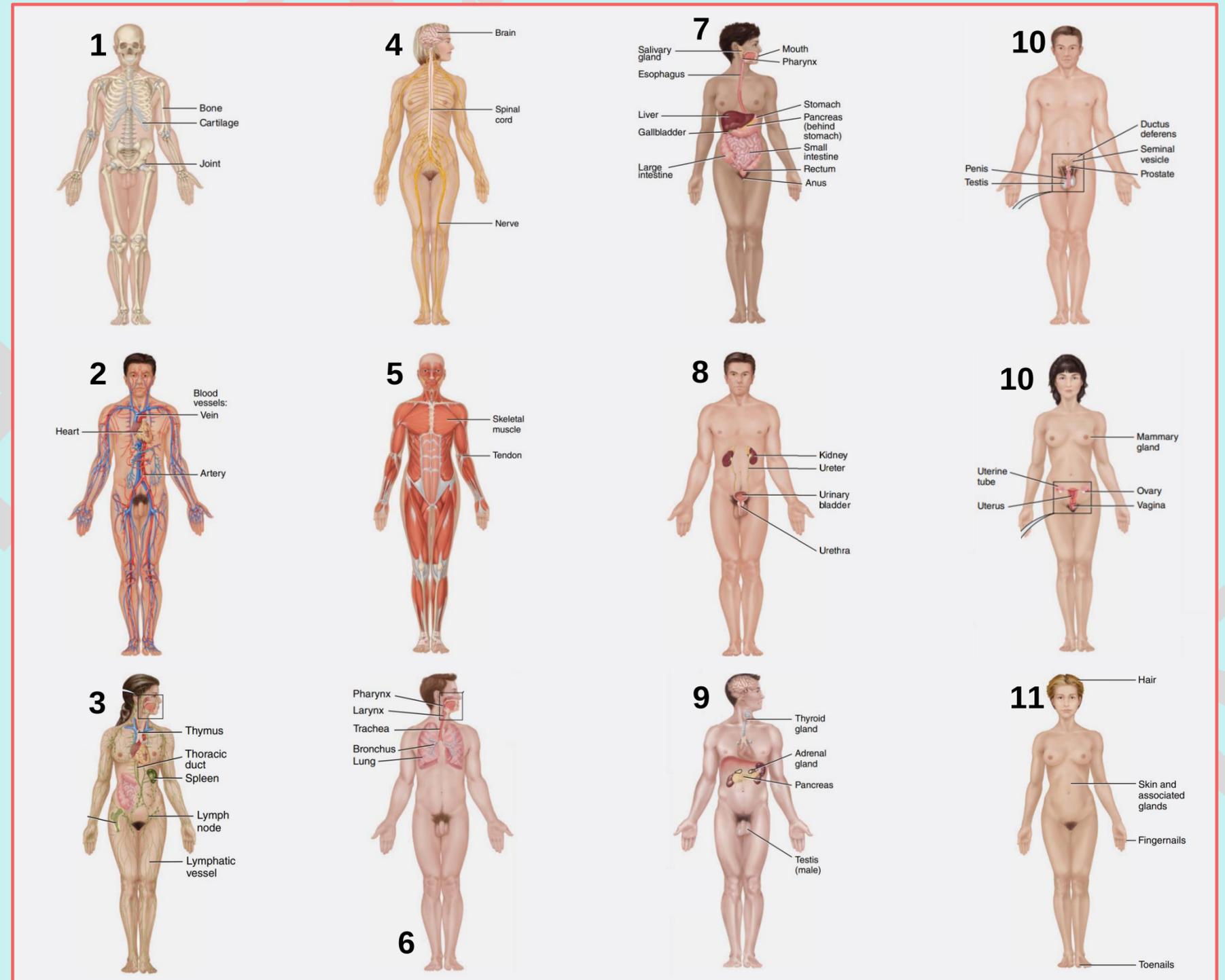

➤ Principal Systems of the body:

1. Skeletal System



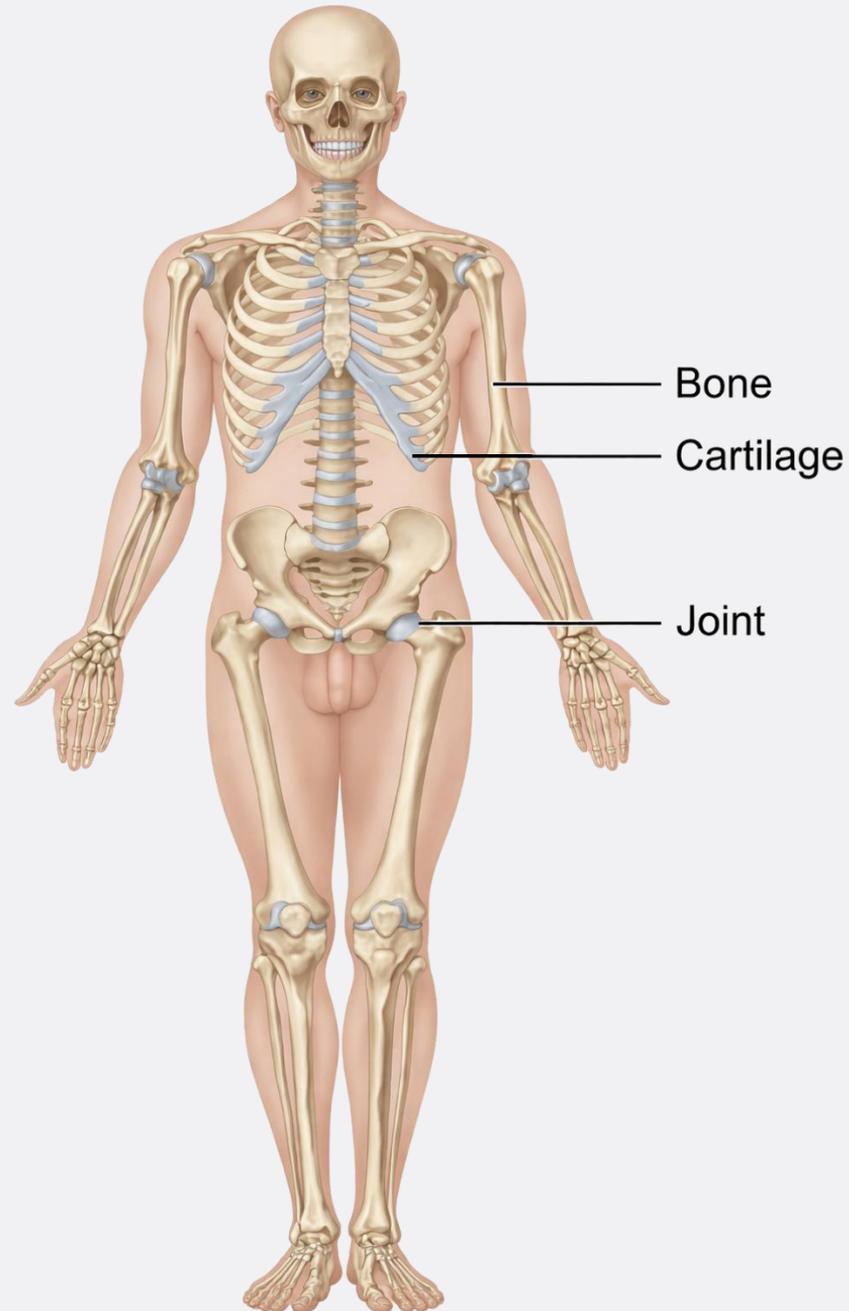

Components:

- Bones and joints of the body and their associated cartilages

Functions:

- Supports and protects body;
- Provides surface area for muscle attachments;
- Aids body movements;
- Houses cells that produce blood cells;
- Stores minerals and lipids (fats)

➤ Principal Systems of the body:

2. Cardiovascular System



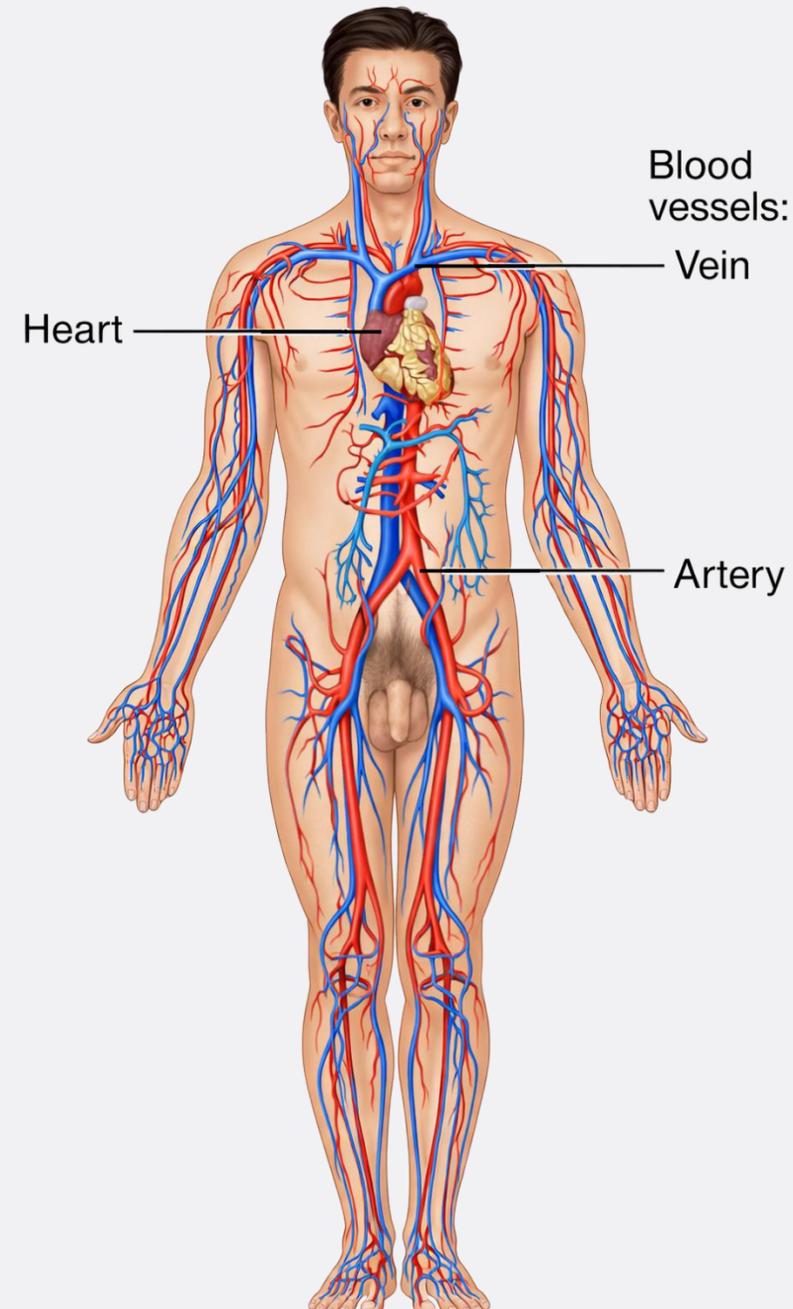

Components:

- **Blood, heart, and blood vessels**

Functions:

- **Heart pumps blood through blood vessels;**
- **Blood carries oxygen and nutrients to cells and carbon dioxide and wastes away from cells**

➤ Principal Systems of the body:

3. Lymphatic System



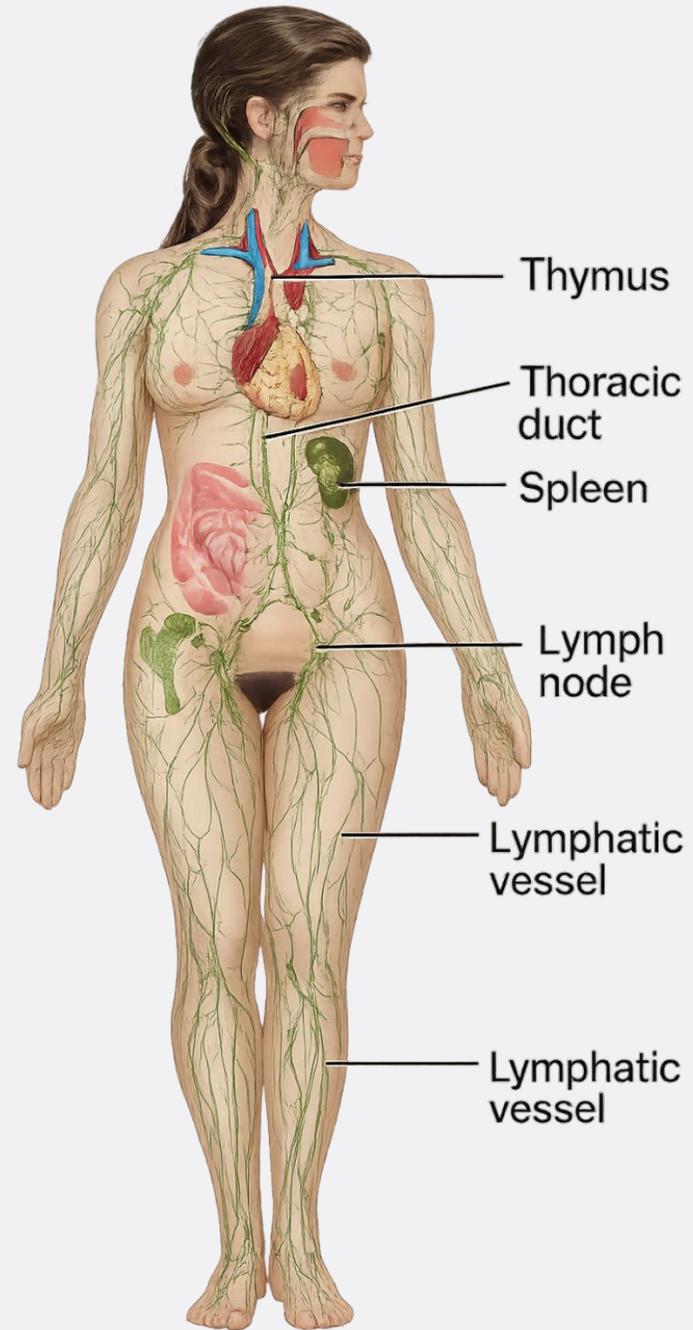

Components:

- Lymphatic fluid and vessels; spleen, thymus, lymph nodes, and tonsils

Functions:

- Returns proteins and fluid to blood;
- Contains sites of maturation and proliferation of B cells and T cells that protect against disease-causing microbes

➤ Principal Systems of the body:

4. Nervous System



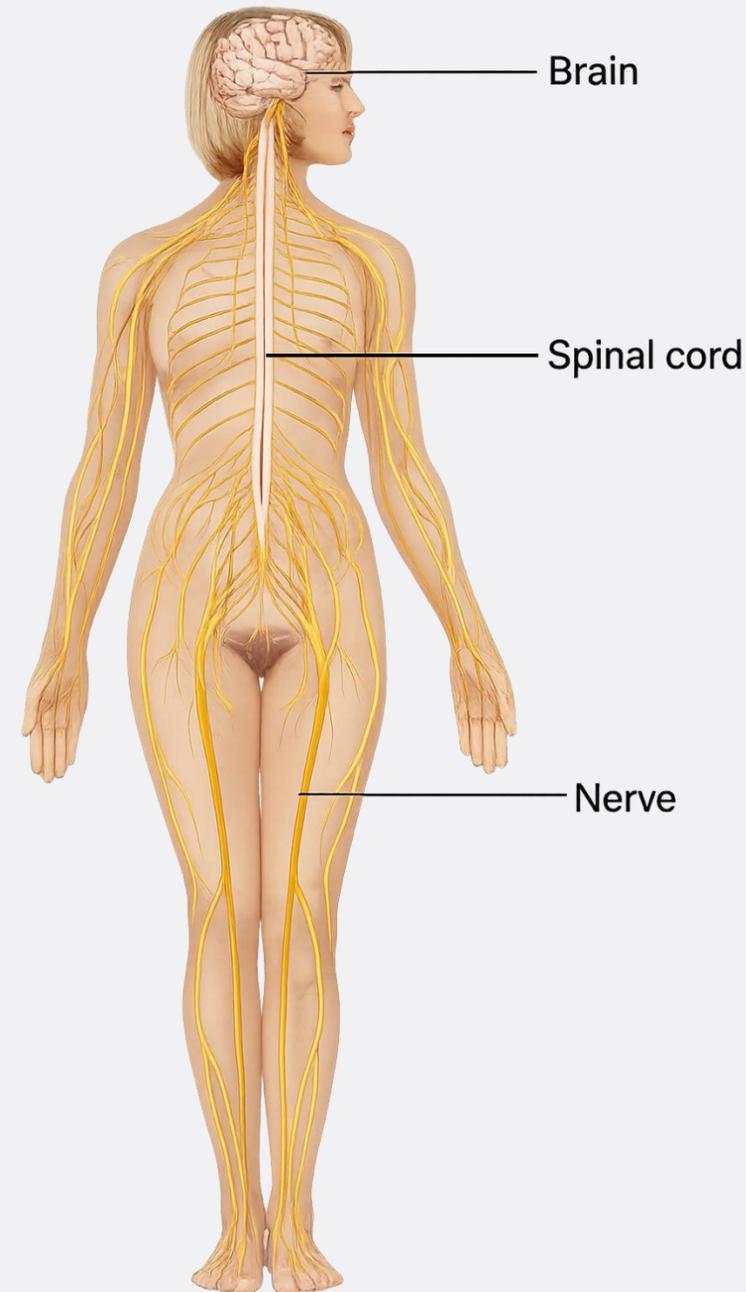

Components:

- Brain, spinal cord, nerves, and special sense organs, such as eyes and ears.

Functions:

- Generates action potentials (nerve impulses) to regulate body activities;
- Interprets changes, and responds by causing muscular contractions or glandular secretions.

➤ Principal Systems of the body:

5. Muscular System



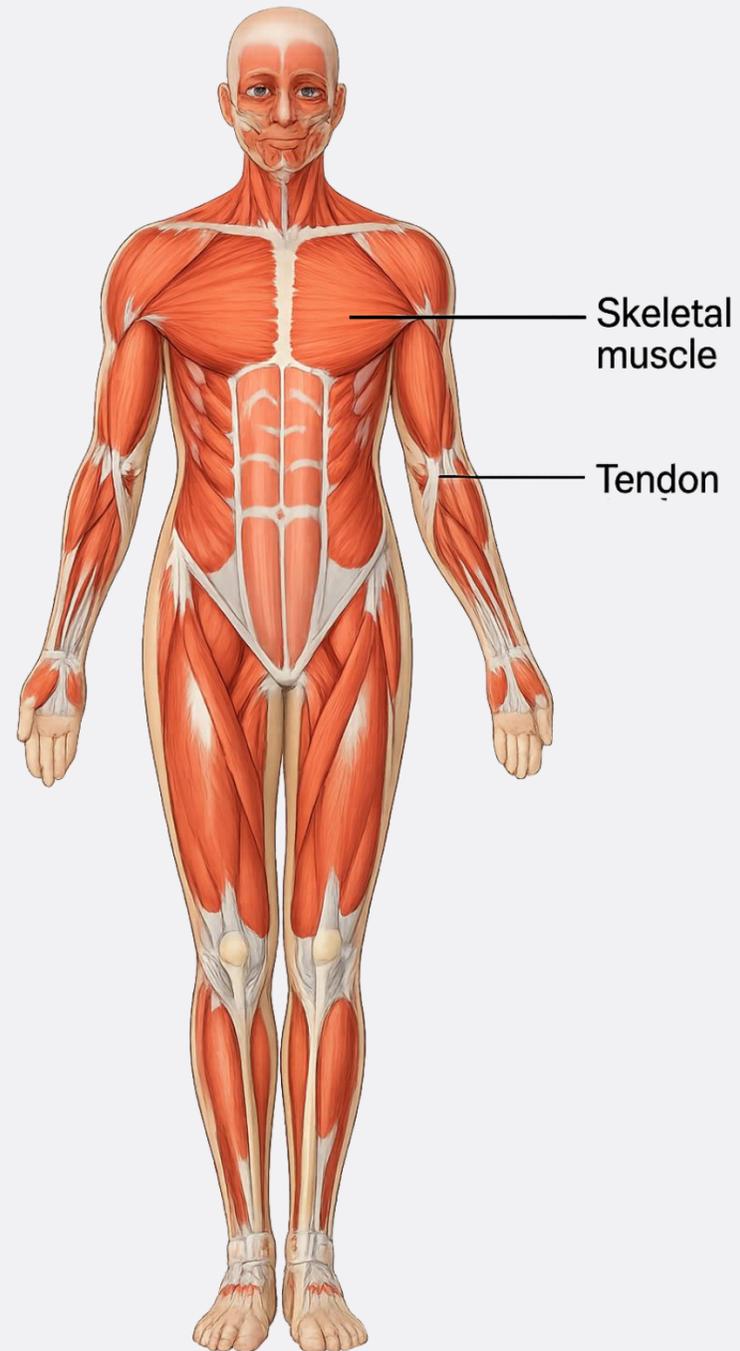

Components:

- Skeletal muscle tissue.

Functions:

- Participates in body movements, such as walking;
- Maintains posture;
- Produces heat

➤ Principal Systems of the body:

6. Respiratory System



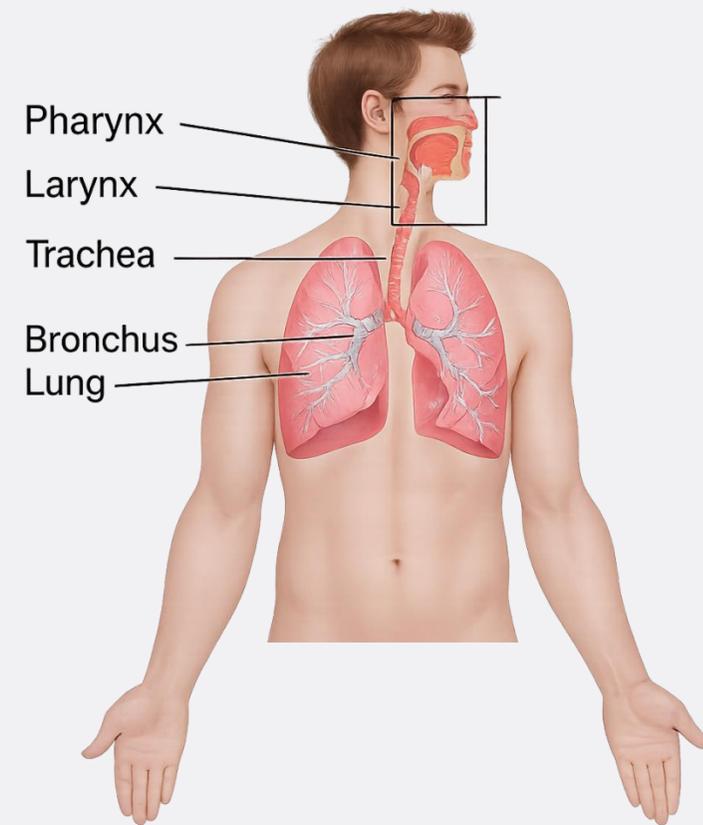

Components:

- Lungs and air passageways such as the pharynx, larynx, trachea, and bronchial tubes

Functions:

- Transfers oxygen from inhaled air to blood and carbon dioxide from blood to exhaled air;
- Air flowing out of lungs through vocal cords produces sounds

➤ Principal Systems of the body:

7. Digestive System



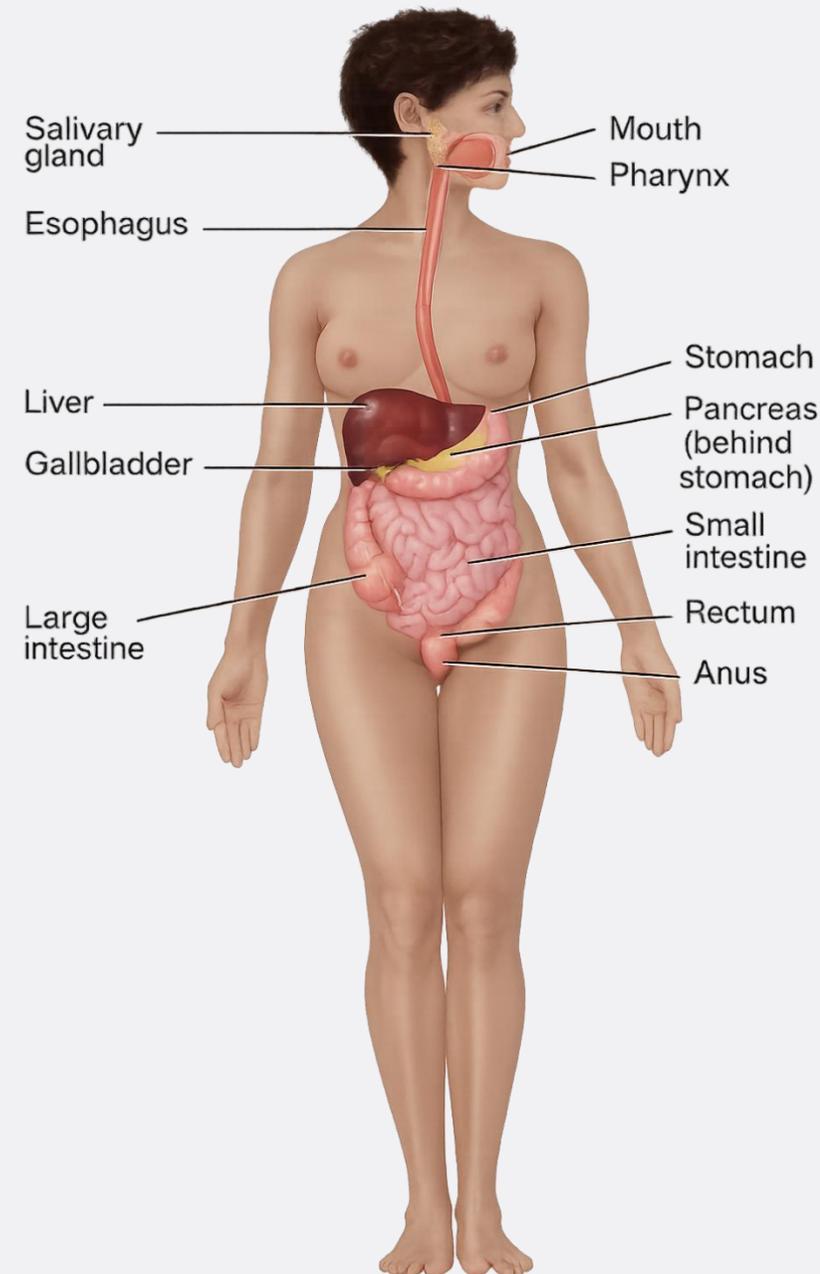

Components:

- **Organs of gastrointestinal tract, that includes the mouth, pharynx, esophagus, stomach, small and large intestines, and anus;**
- **Accessory organs that assist in digestive processes, such as salivary glands, liver, gallbladder, and pancreas**

Functions:

- **Achieves physical and chemical breakdown of food;**
- **Absorbs nutrients**

➤ Principal Systems of the body:

8. Urinary System



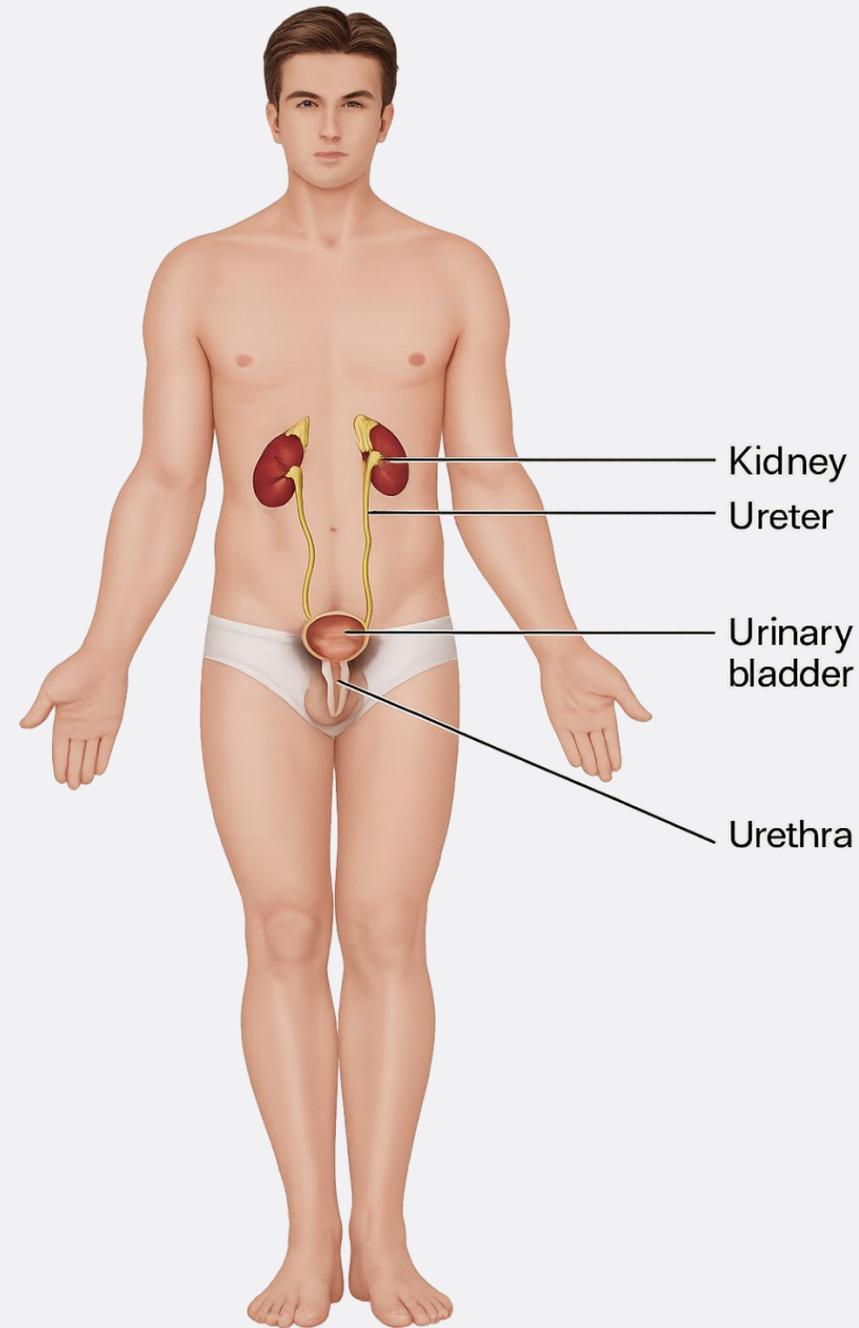

Components:

- Kidneys, ureters, urinary bladder, and urethra

Functions:

- Produces, stores, and eliminates urine;
- Helps maintain the acid–base balance of body fluids;
- maintains body's mineral balance

➤ Principal Systems of the body:

9. Endocrine System



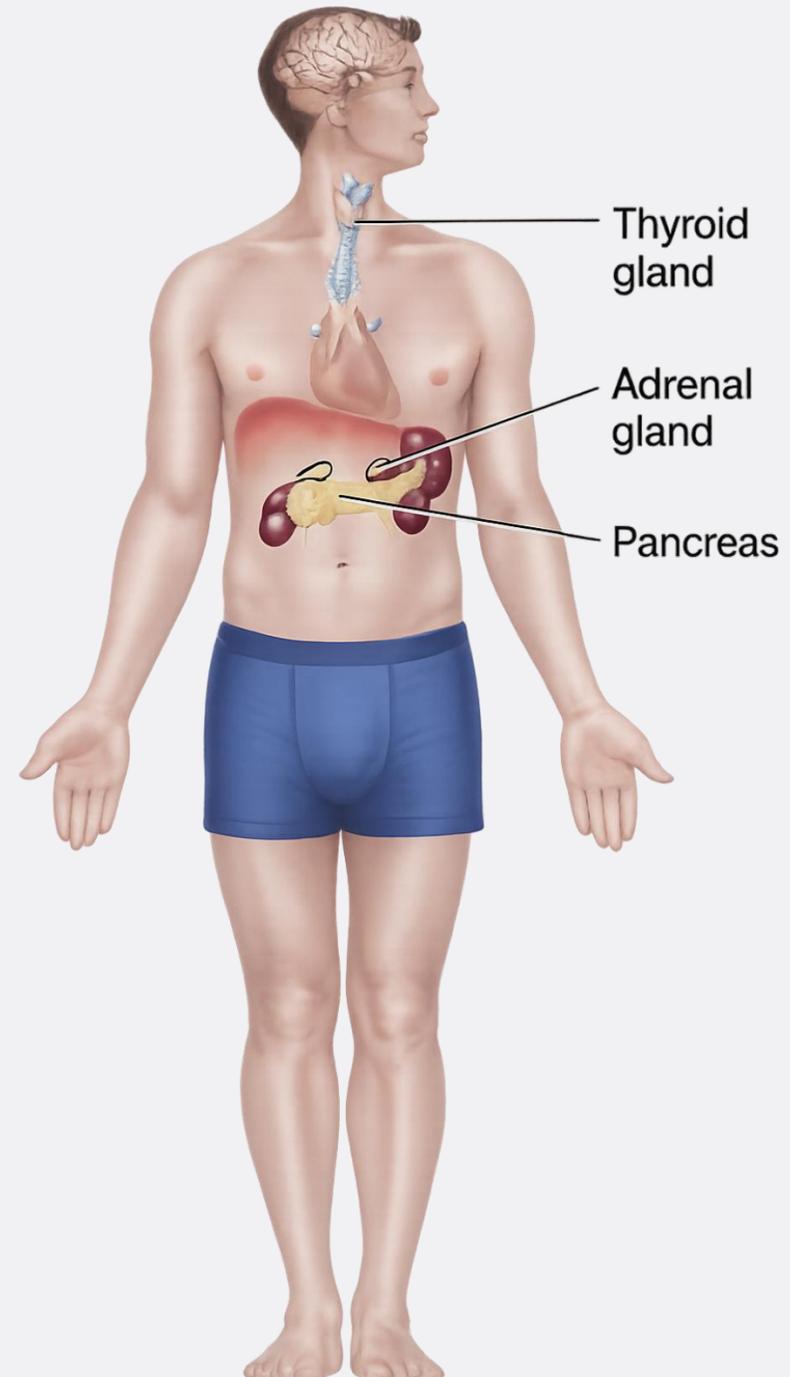

Components:

- **Hormone-producing glands (pineal gland, hypothalamus, pituitary gland, thymus, thyroid gland, parathyroid glands, adrenal glands, pancreas, ovaries, and testes)**

Functions:

- **Regulates body activities by releasing hormones (chemical messengers transported in blood from endocrine gland or tissue to target organ)**

➤ Principal Systems of the body:

10. Reproductive System



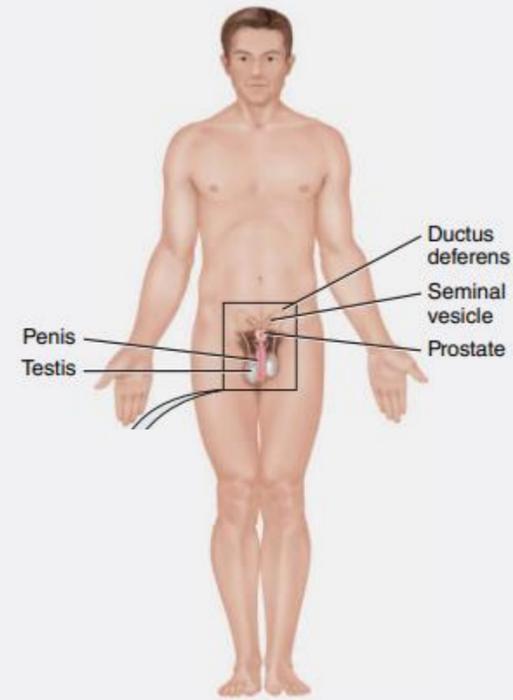

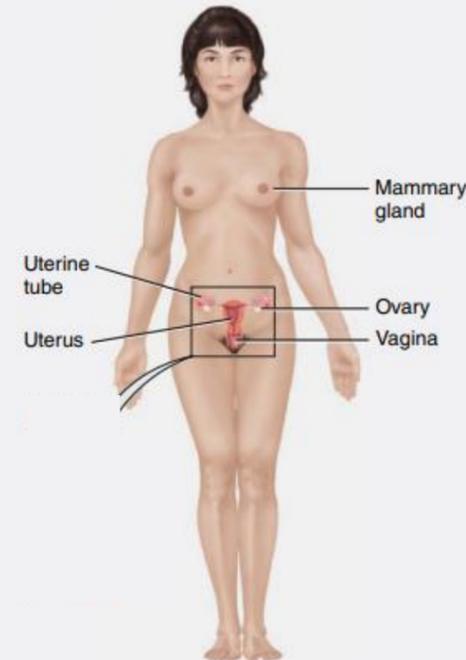

Components:

- In males: testes, epididymis, ductus or (vas) deferens, seminal vesicles, prostate, and penis.
- In females: ovaries, uterine tubes or fallopian tubes, uterus, vagina, and mammary glands.

Functions:

- Produce gametes (sperm or oocytes) that unite to form a new organism;
- Release hormones that regulate reproduction and other body processes

➤ Principal Systems of the body:

11. Integumentary System



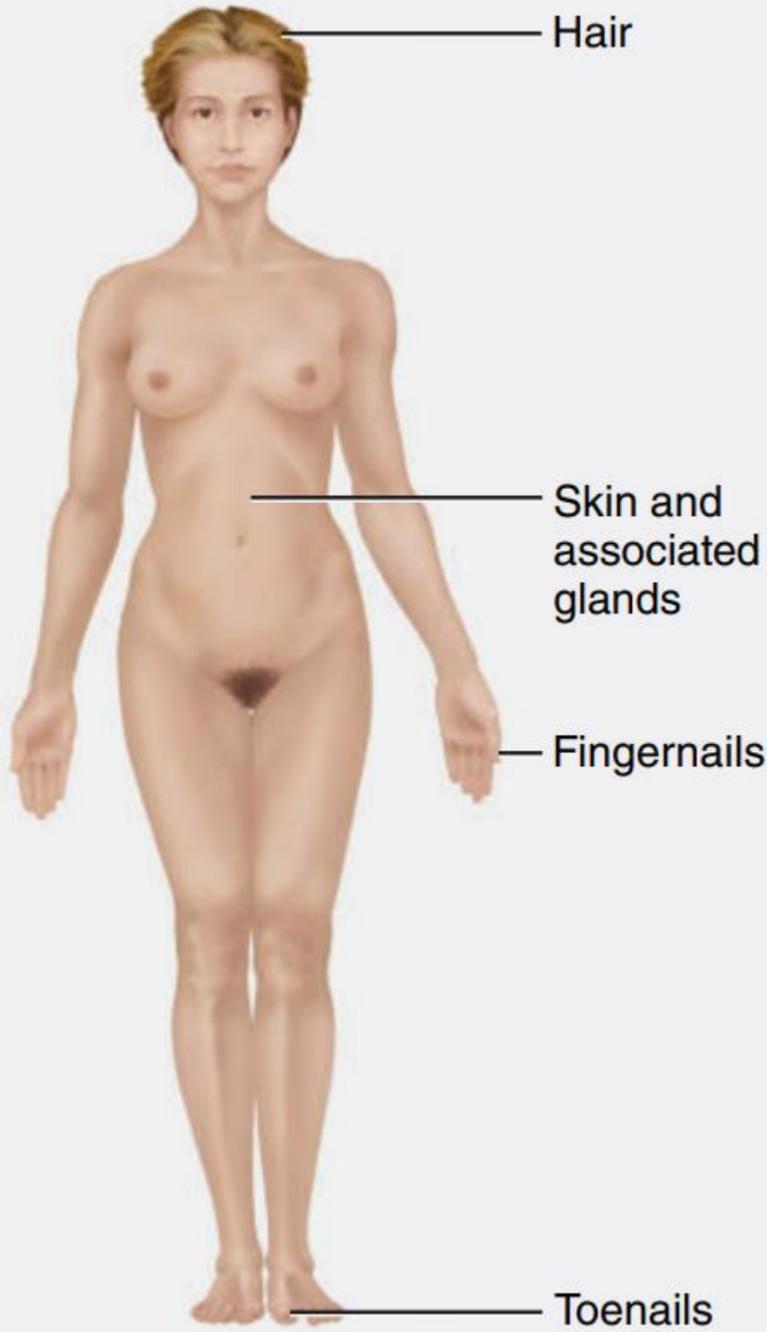

The diagram shows a female human figure from the front. Four labels with lines pointing to specific parts of the body are present: 'Hair' points to the head, 'Skin and associated glands' points to the torso, 'Fingernails' points to the right hand, and 'Toenails' points to the feet.

Components:

- Skin and associated structures, such as hair, fingernails and toenails, and sweat glands.

Functions:

- Protects body;
- Helps regulate body temperature;
- Helps make vitamin D;
- Detects sensations such as touch, pain, warmth, and cold;

Course Outline:

1 Introduction and Terminology

2 Skeletal System

3 Cardiovascular System

4 Lymphatic System

5 Nervous System

6 Muscular System

7 Respiratory System

8 Digestive System

9 Urinary System

10 Endocrine System

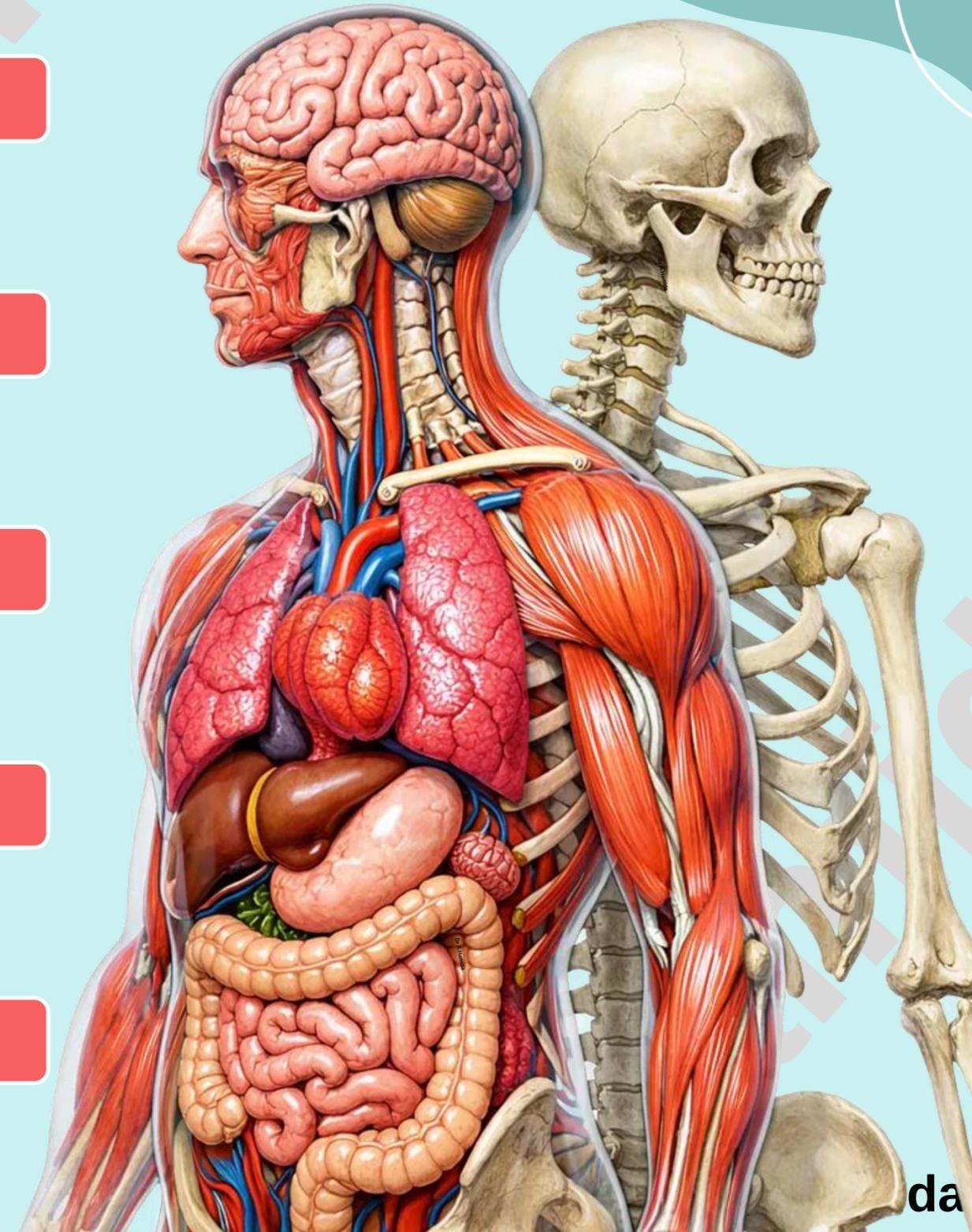

Resources: Books

Snell's Clinical Anatomy



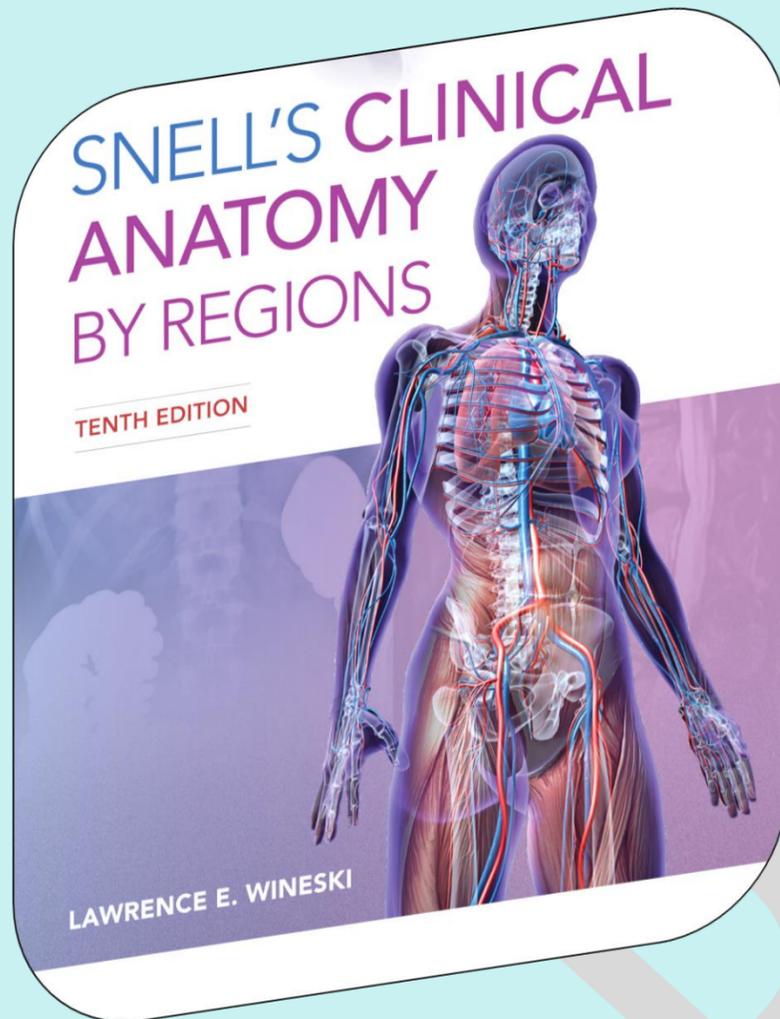

Tortora Principles of Anatomy and Physiology



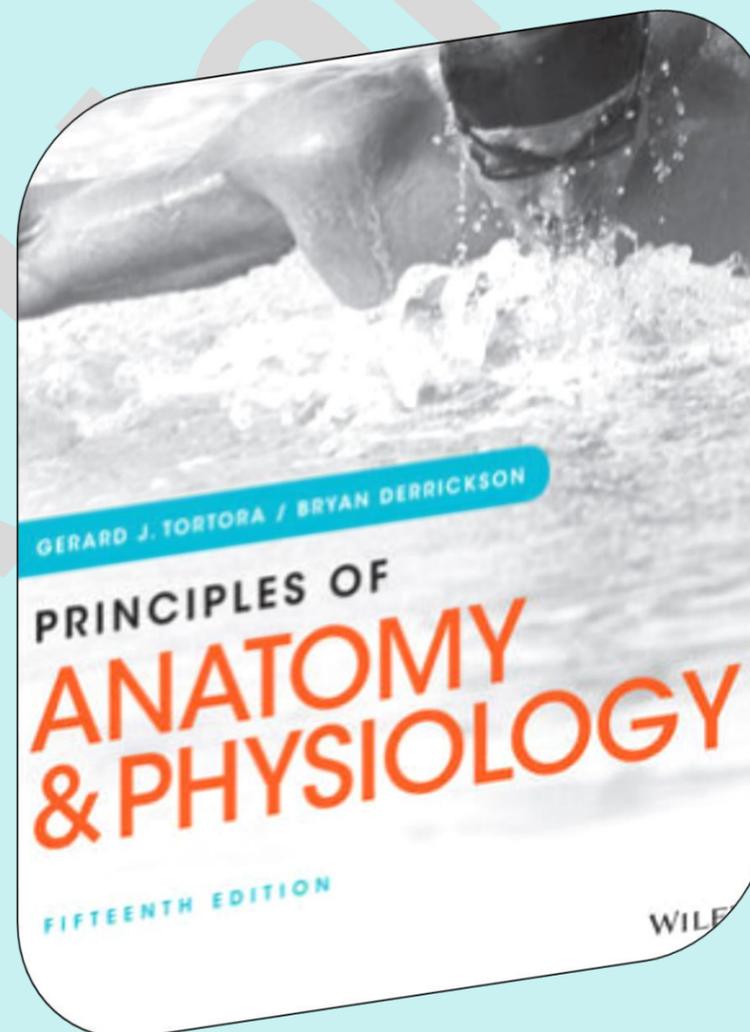

Grant's Atlas of Anatomy



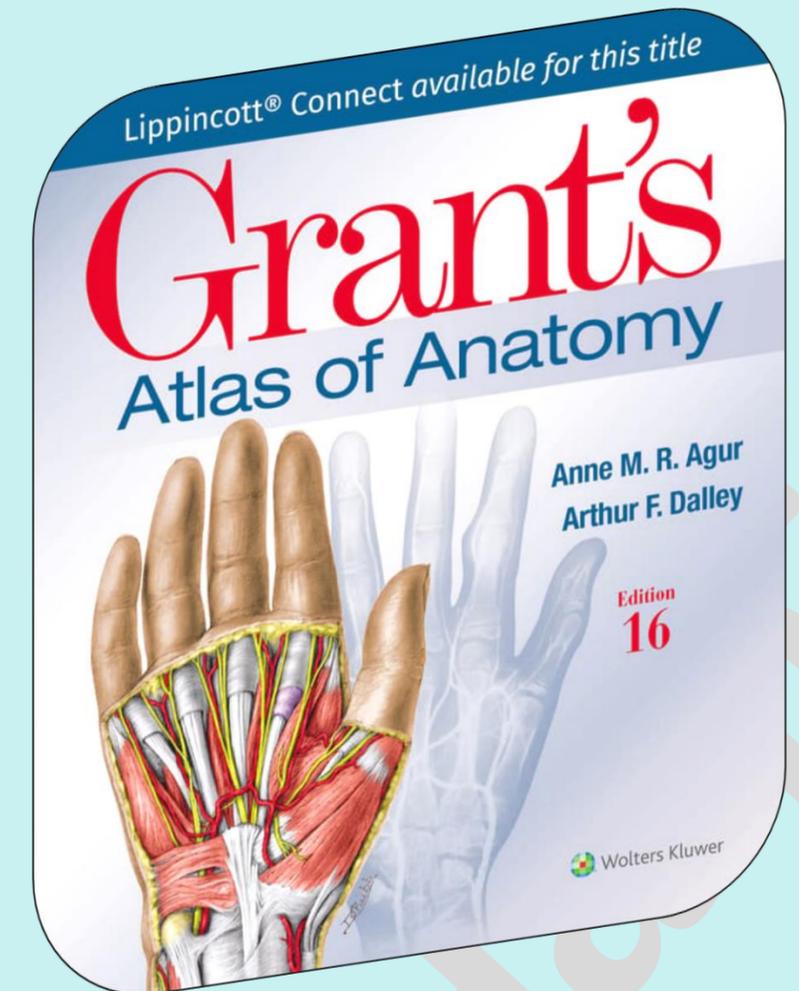

Resources: **Online**

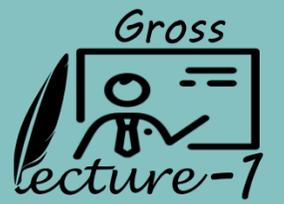

E-learning JU

The screenshot shows the homepage of the E-learning Office. At the top left is a small logo, followed by a 'Home' link. On the right side of the header, there is a language selector set to 'English (en)' and a 'Log in' link. The main content area has a blue background with a digital theme, including a smartphone illustration and various geometric patterns. The text 'مكتب التعلم الالكتروني' (E-learning Office) is written in Arabic, with 'Elearning Office' in English below it. At the bottom of the page, the text 'E-learning System' is displayed. A small watermark 'Activate Windows' is visible in the bottom right corner of the screenshot.

1

Introduction and Terminology



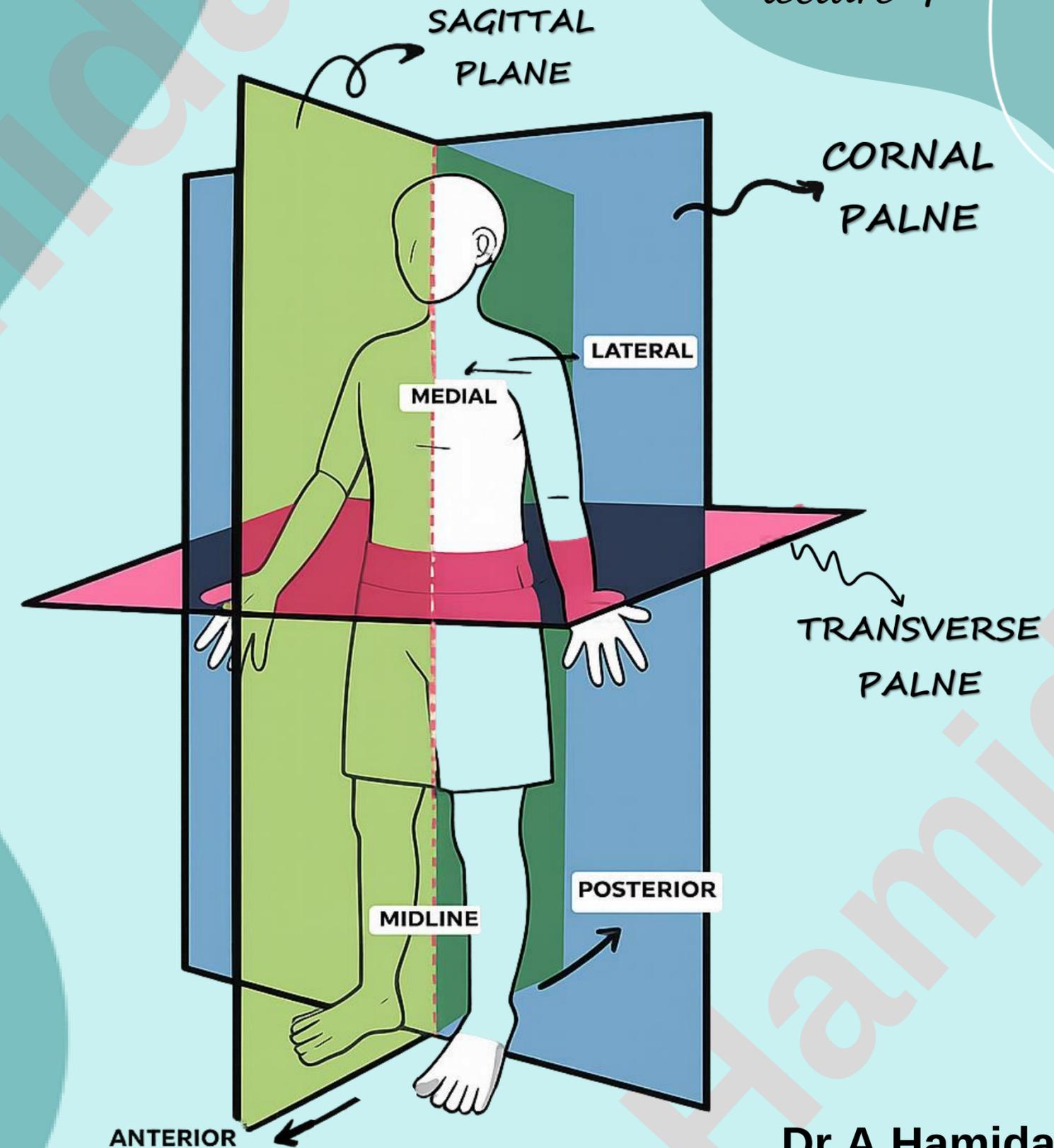

1

Introduction and Terminology



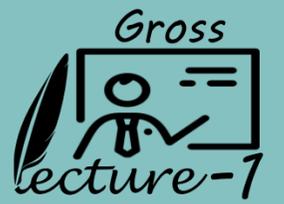

Lecture Outline:

1.1 Anatomical Position

1.2 Anatomical Planes

1.3 Directional Terms

1.4 Body Cavities

1.5 Body Cavity Membranes

1.1

Anatomical Position

- It is the universally standard position that medical professionals use to communicate information concerning parts of the body.
- One must visualize this position in the mind when describing patients (or cadavers), whether they are lying on their sides, supine or prone.
- **In Anatomical Position:**
 1. The body stands erect.
 2. The head is upright, and the eyes are directed forward, looking straight ahead.
 3. The upper limbs are at the side of the body with the palms facing forward, the fingers extended downward, and the thumbs pointing laterally.
 4. The lower limbs are parallel, with the feet flat on the floor and the toes pointing forward.

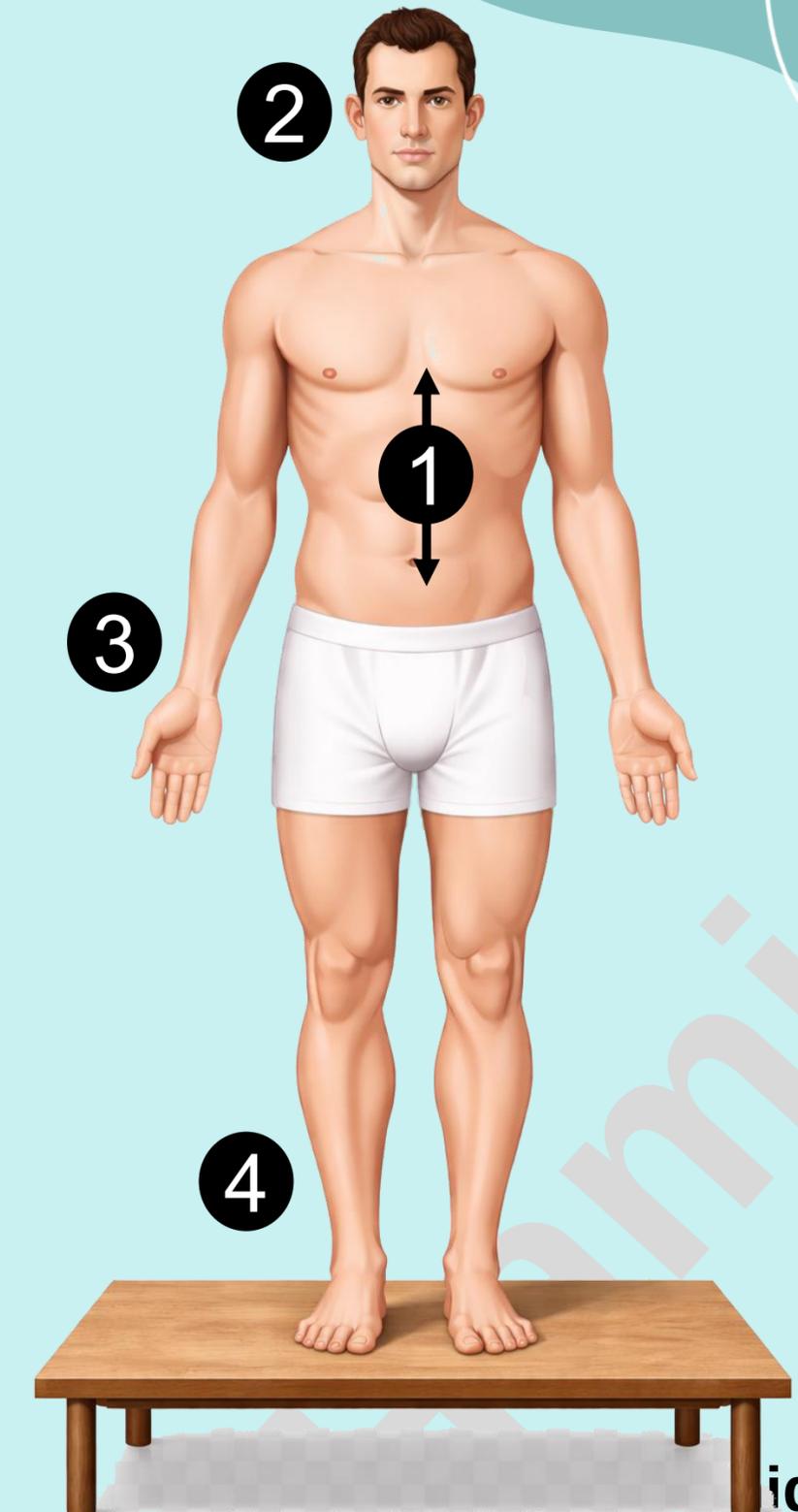

Anatomical Position

➤ Other Positions of the body:

1. Supine Position:

The person lies on the back with face directed upwards.



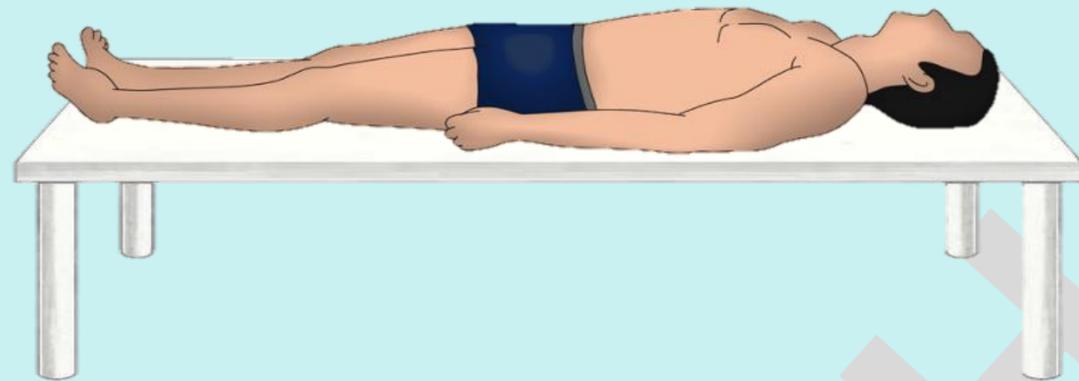

2. Prone Position:

The person lies on his belly (abdomen) with his face directed downwards.



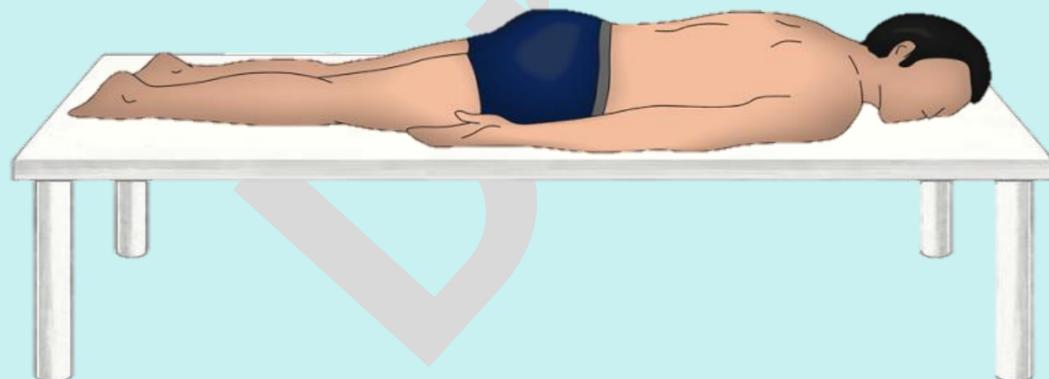

3. Lithotomy Position:

The person lies supine with buttocks at the edge of the table; the hips and knees are semi-flexed and the thighs are abducted.



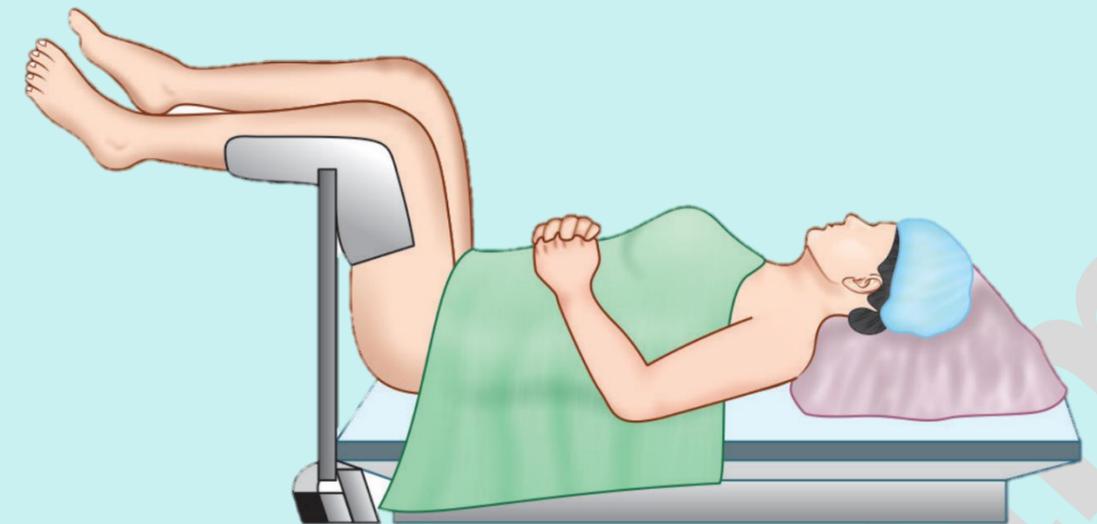

1.2

Anatomical Planes

- A plane is an imaginary flat surface that passes through the body or an organ.
- Commonly used planes in anatomy and medicine:

1. Sagittal Plane.

2. Coronal Plane (Frontal Plane).

3. Transverse Plane (Horizontal Plane).



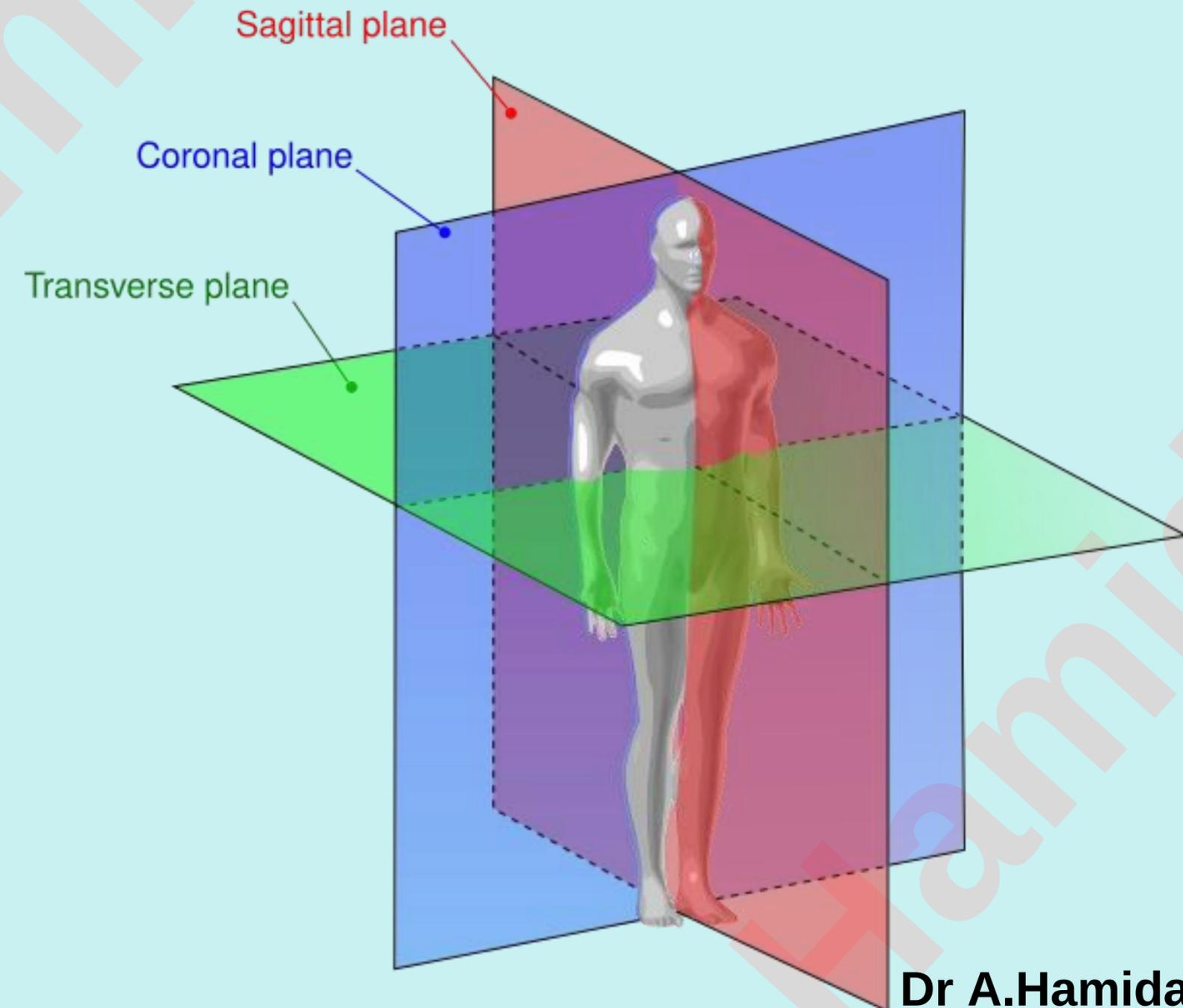

1. Sagittal Plane:

A vertical plane that runs parallel to the longitudinal axis of the body/organ and divides the body or an organ into right and left portions.

i. Midsagittal Plane (median plane):

A sagittal plane that passes through the midline of the body or an organ, dividing it into equal right and left halves.

ii. Para-sagittal Plane :

A sagittal plane that does not pass through the midline but divides the body or an organ into unequal right and left portions.

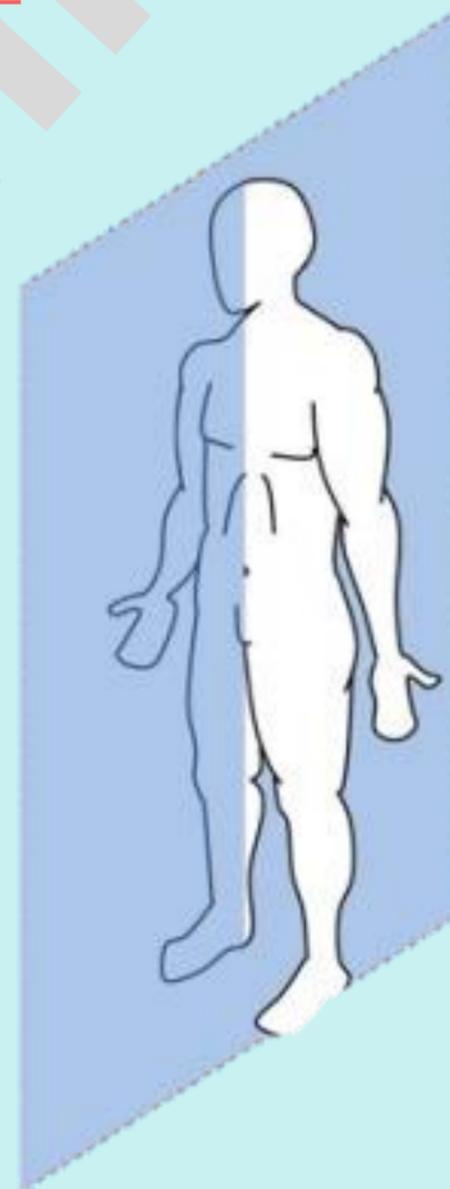

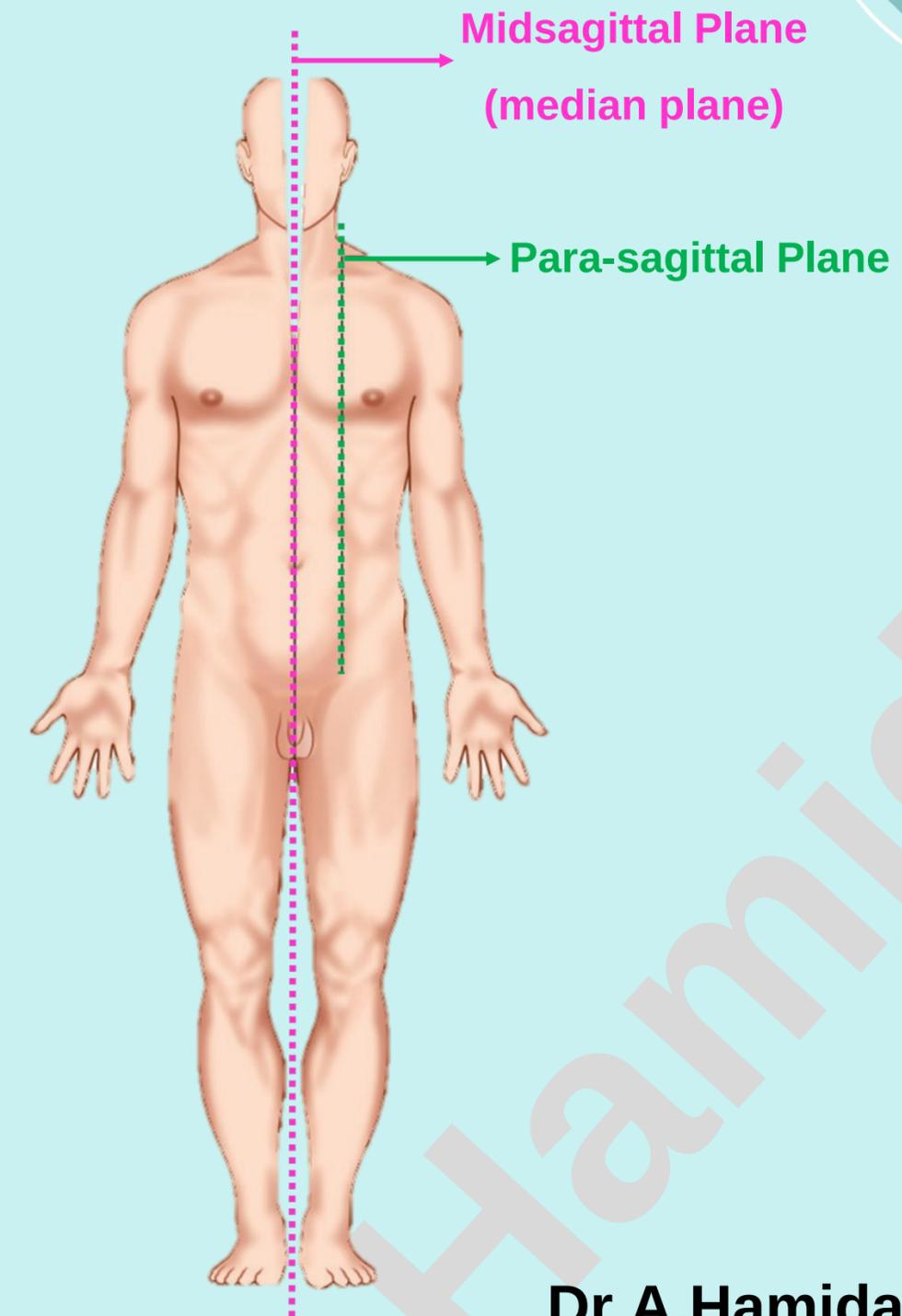

1.2

Anatomical Planes

1. Sagittal Plane:

Midsagittal Plane (median plane)

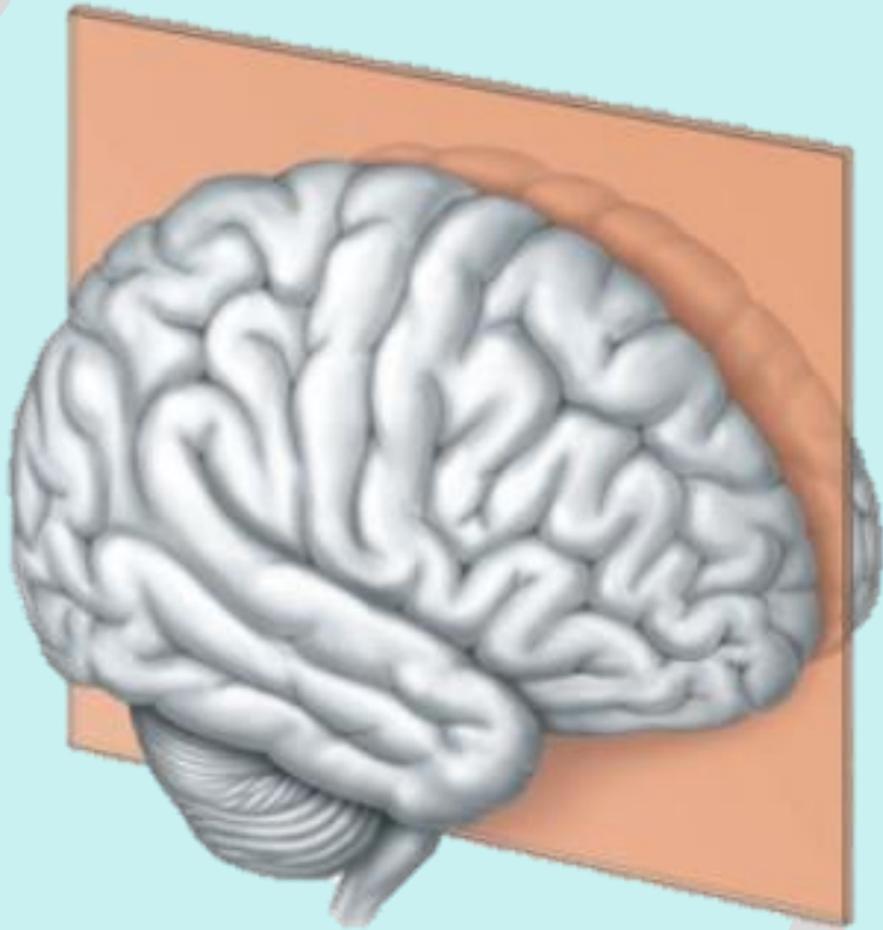

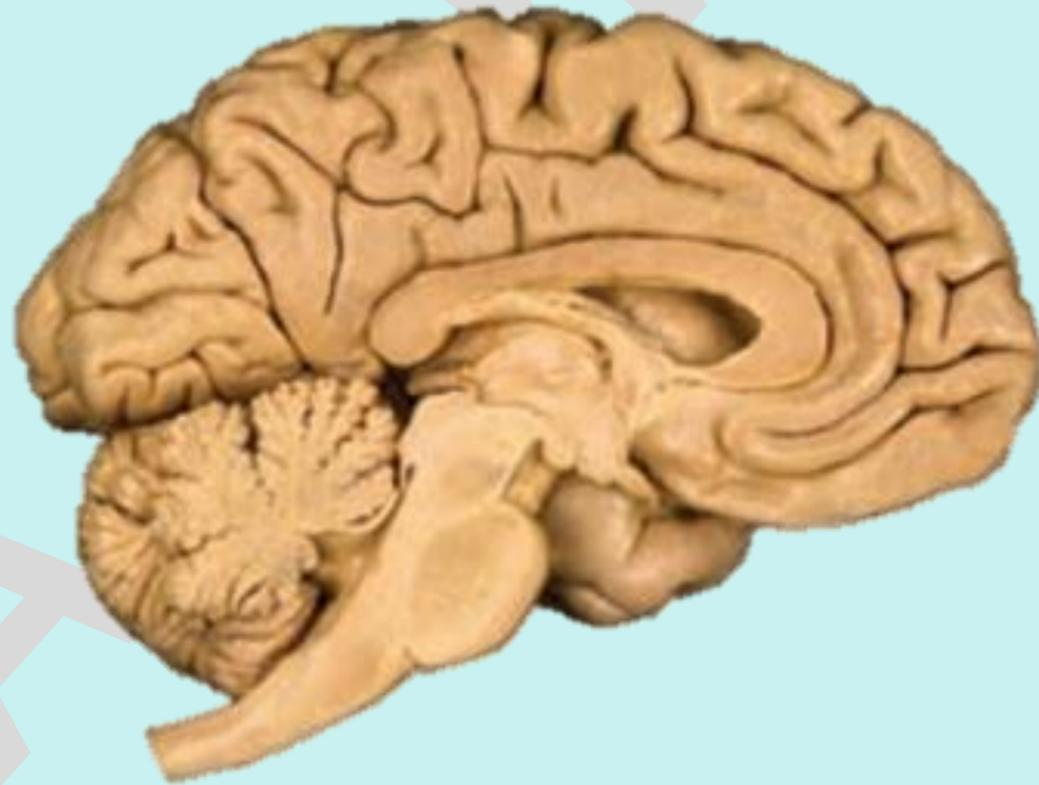

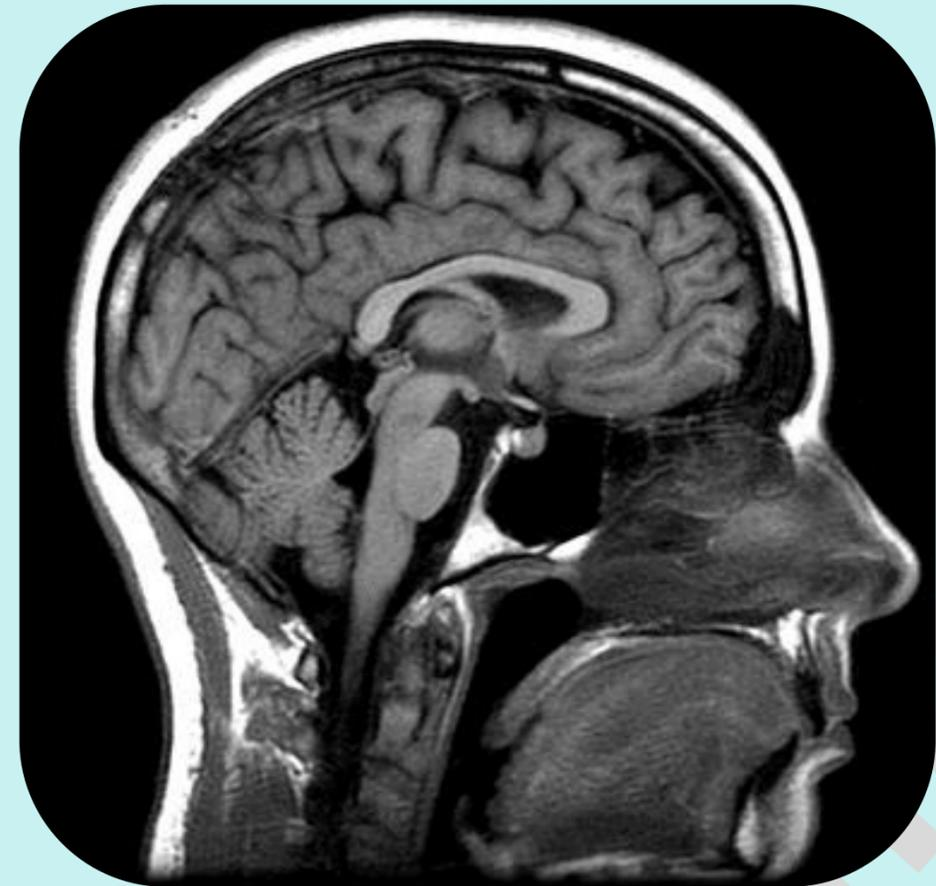

1.2

Anatomical Planes

1. Sagittal Plane:

Midsagittal Plane



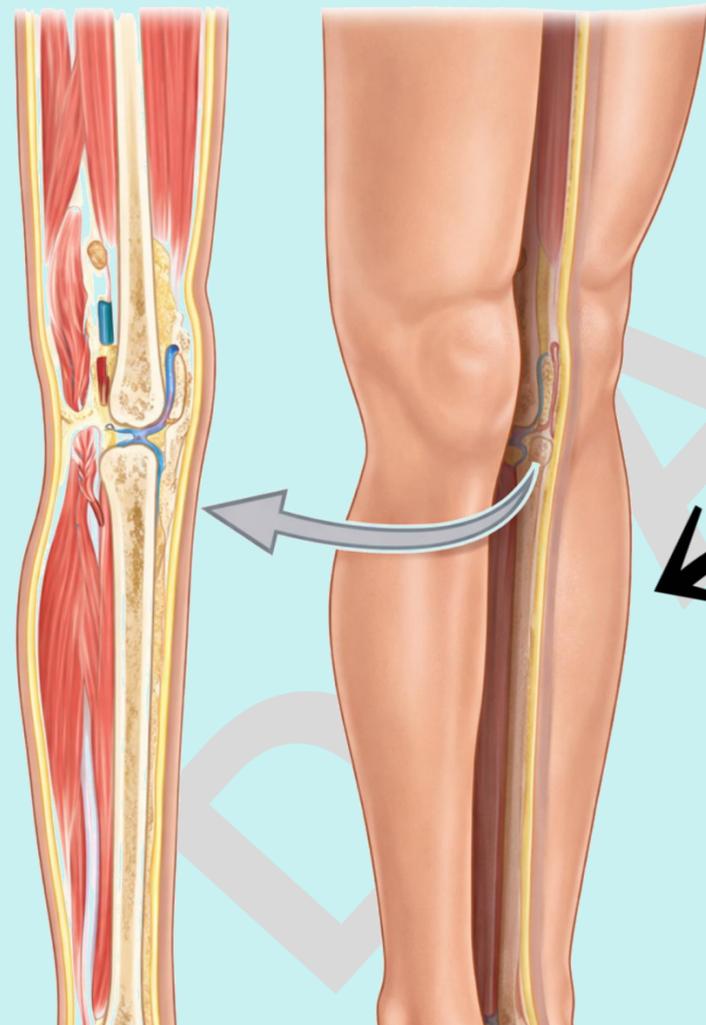

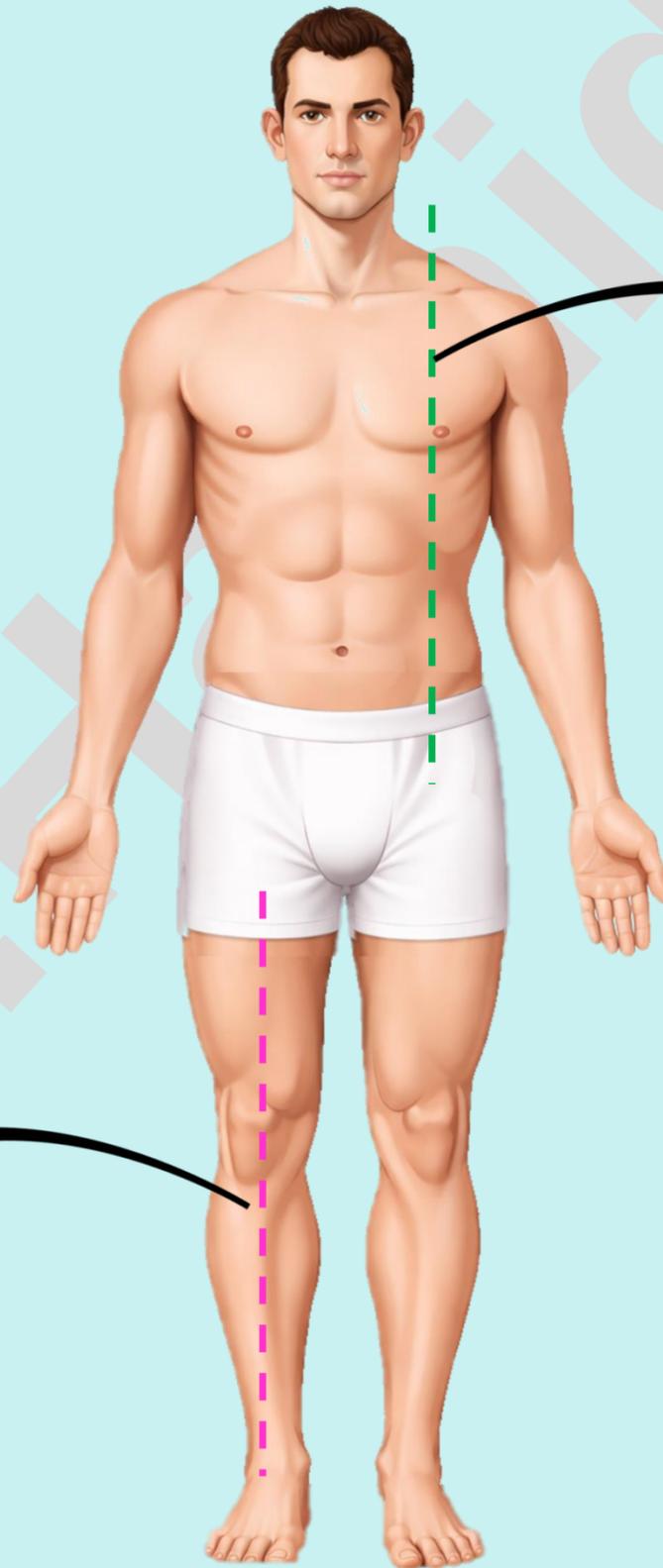

Para-sagittal Plane



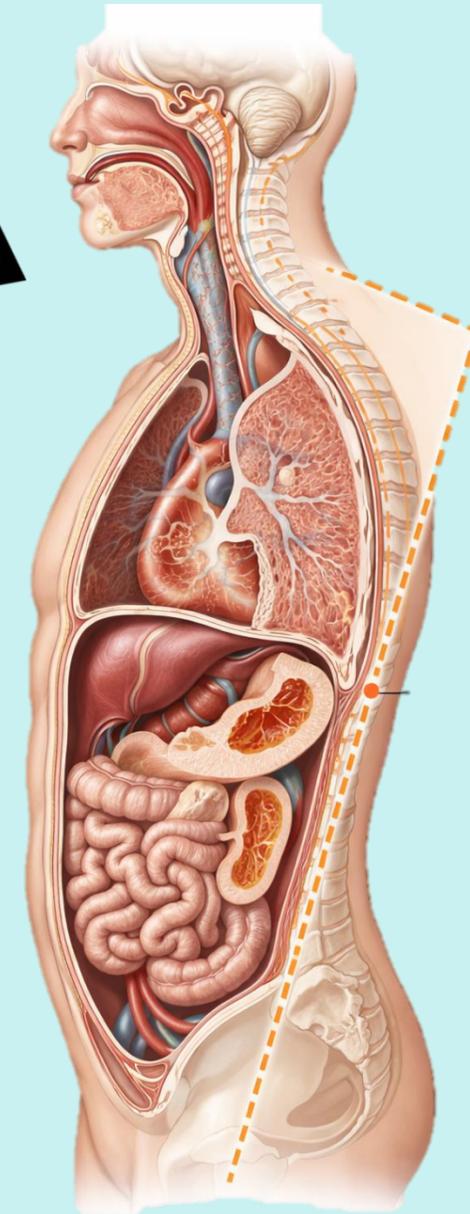

Anatomical Planes

2. Coronal Plane (Frontal Plane):

A vertical plane that runs at right angles to the sagittal plane and divides the body/organ into anterior (front) and posterior (back) portions.



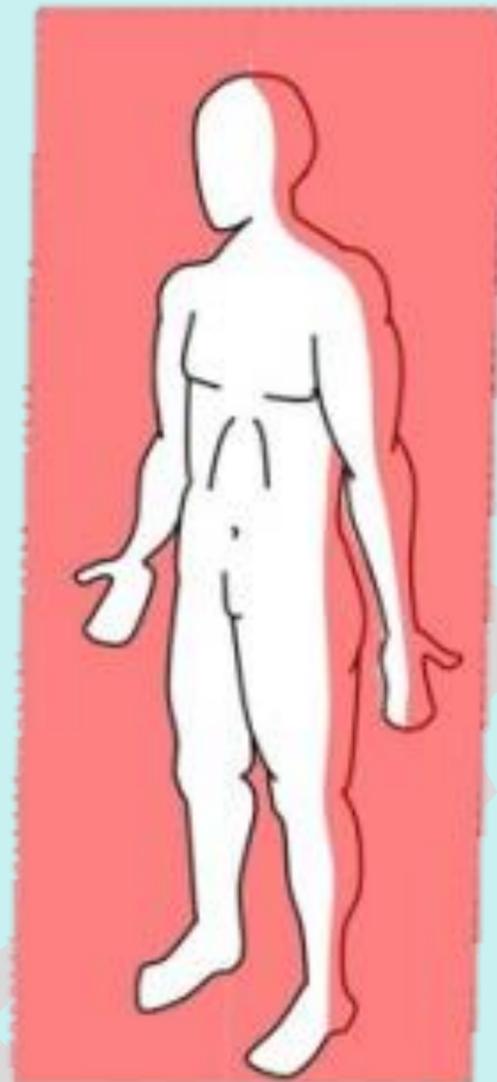

Coronal Plane
(frontal plane)



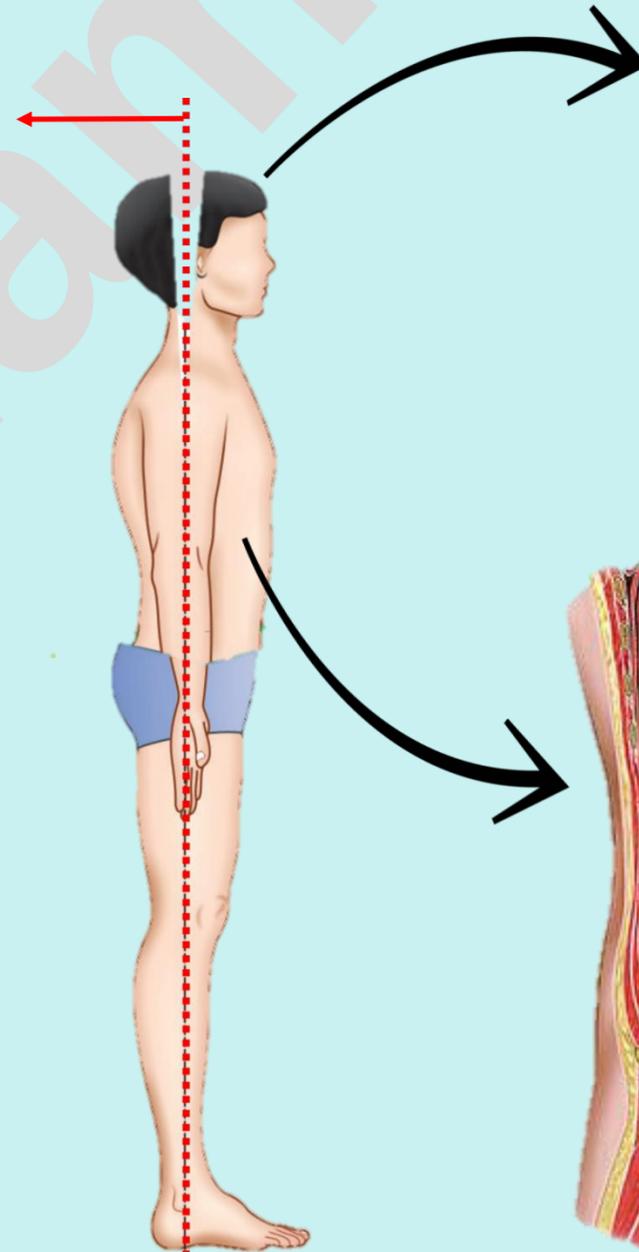

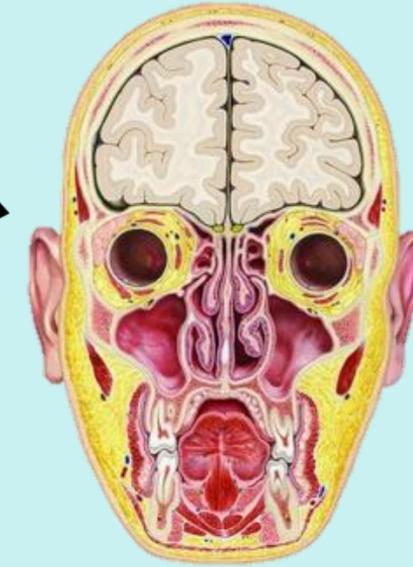

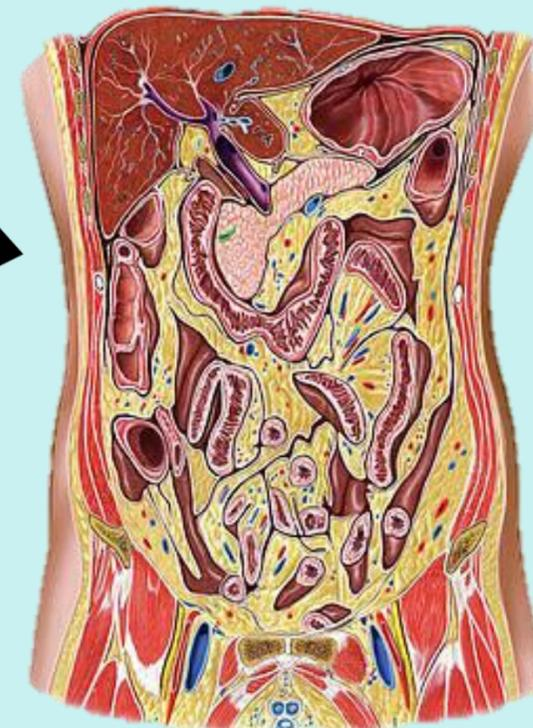

1.2

Anatomical Planes

2. Coronal Plane (Frontal Plane):



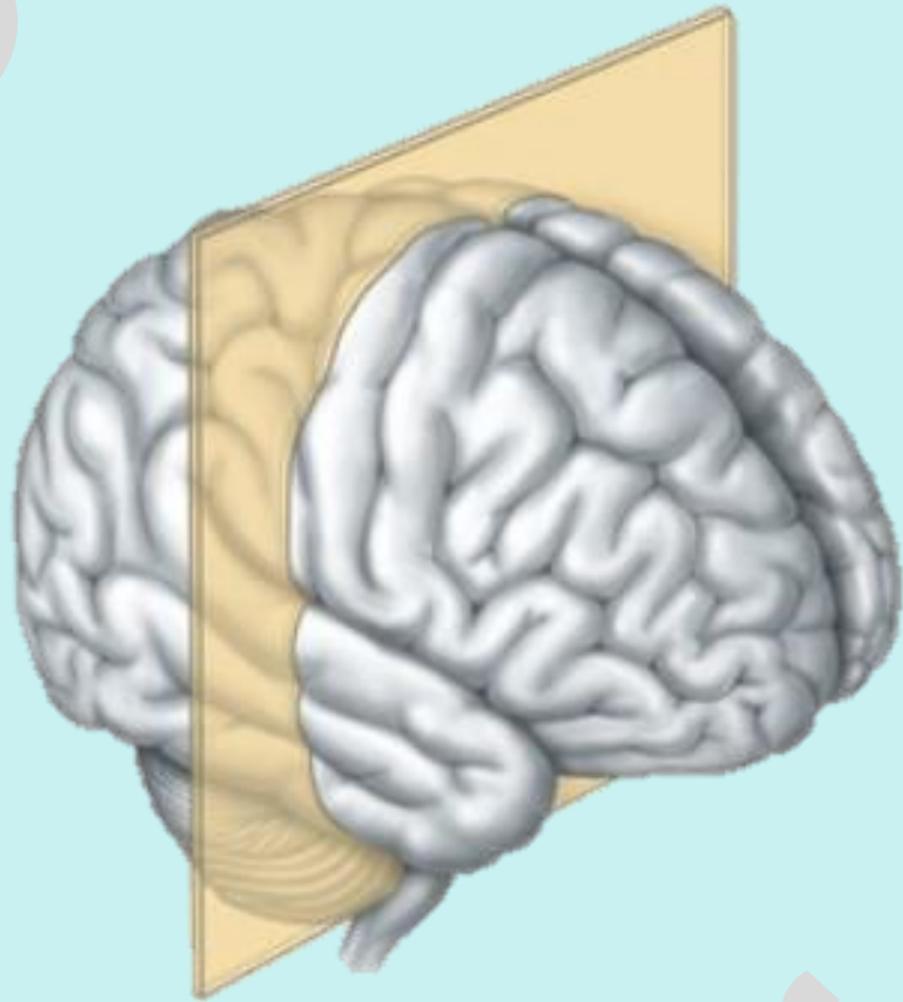

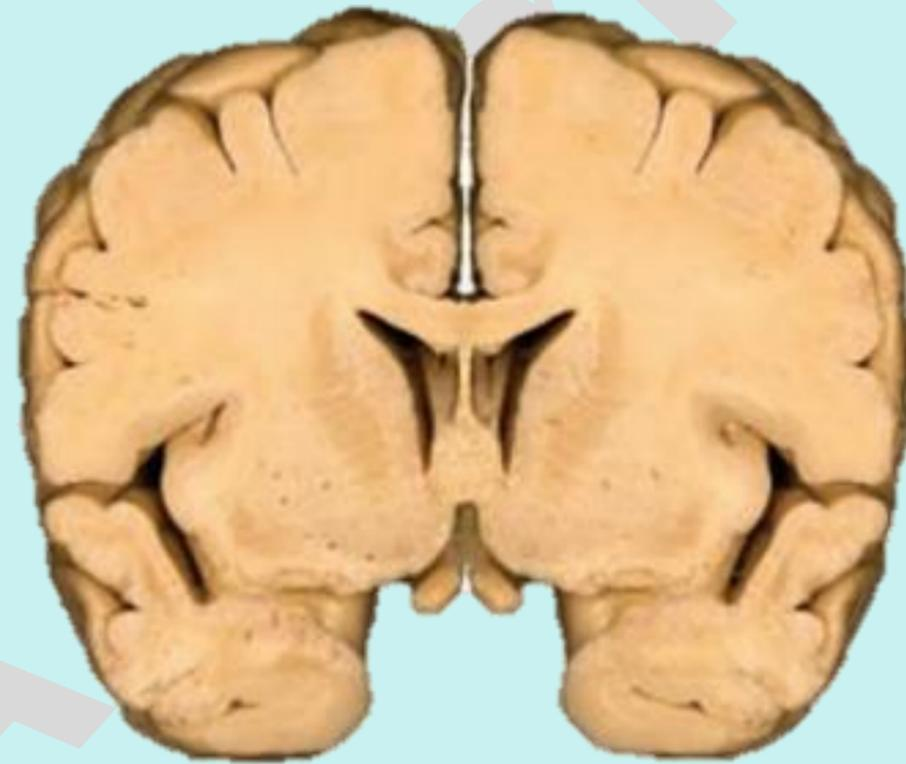

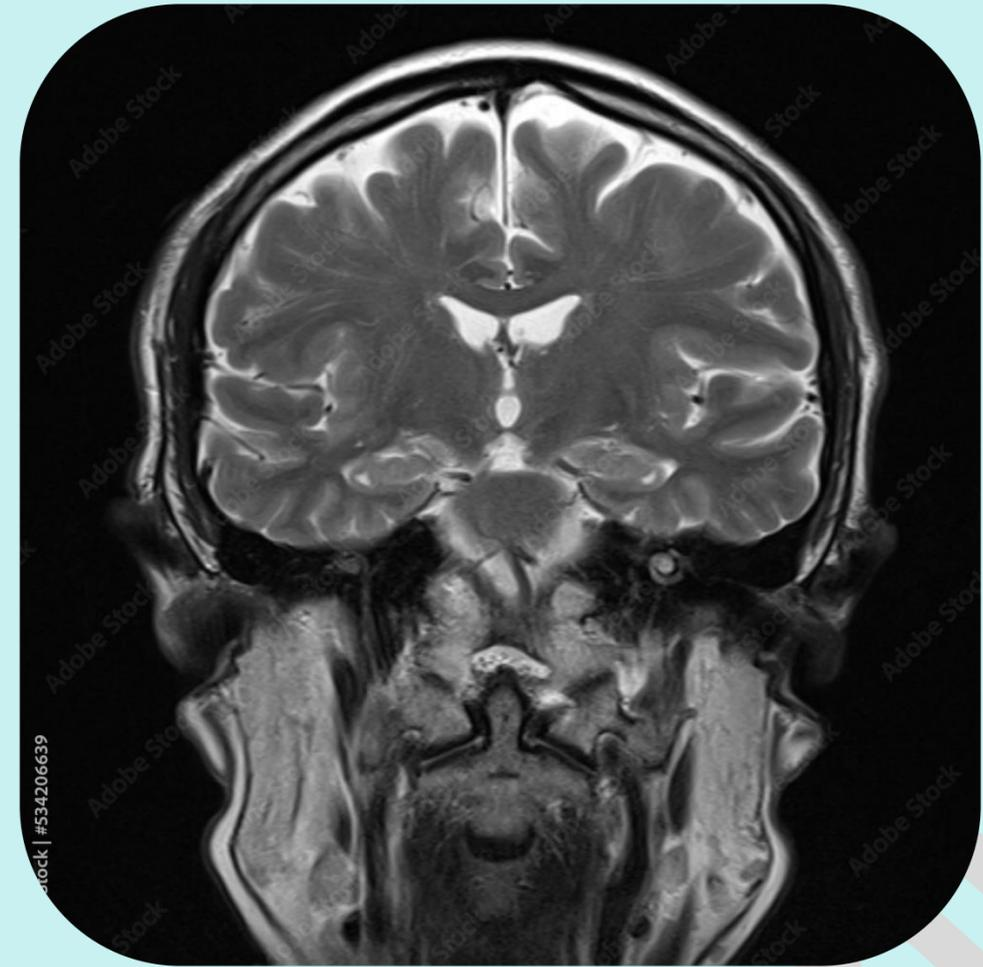

3. Transverse Plane (Horizontal Plane):

A horizontal plane that runs perpendicular to both the sagittal and coronal planes and divides the body/organ into superior (upper) and inferior (lower) portions.



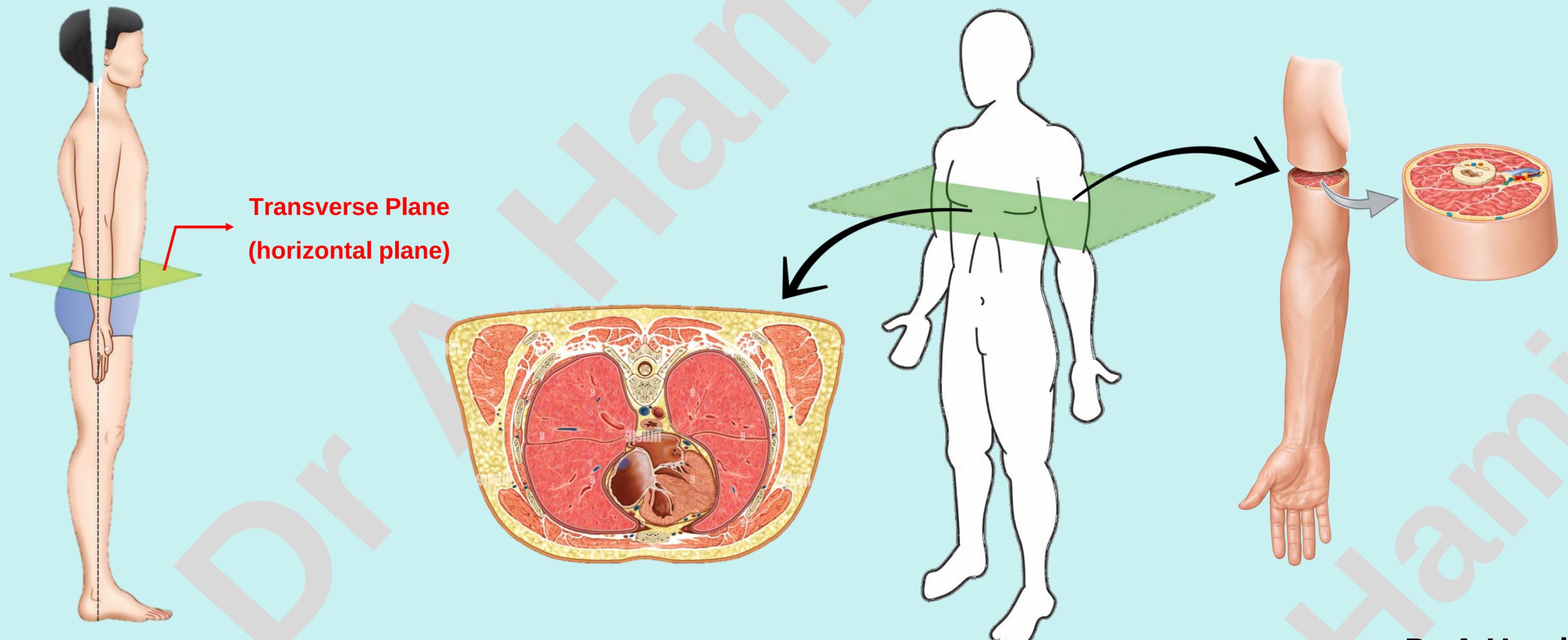

1.2

Anatomical Planes

3. Transverse Plane (Horizontal Plane):

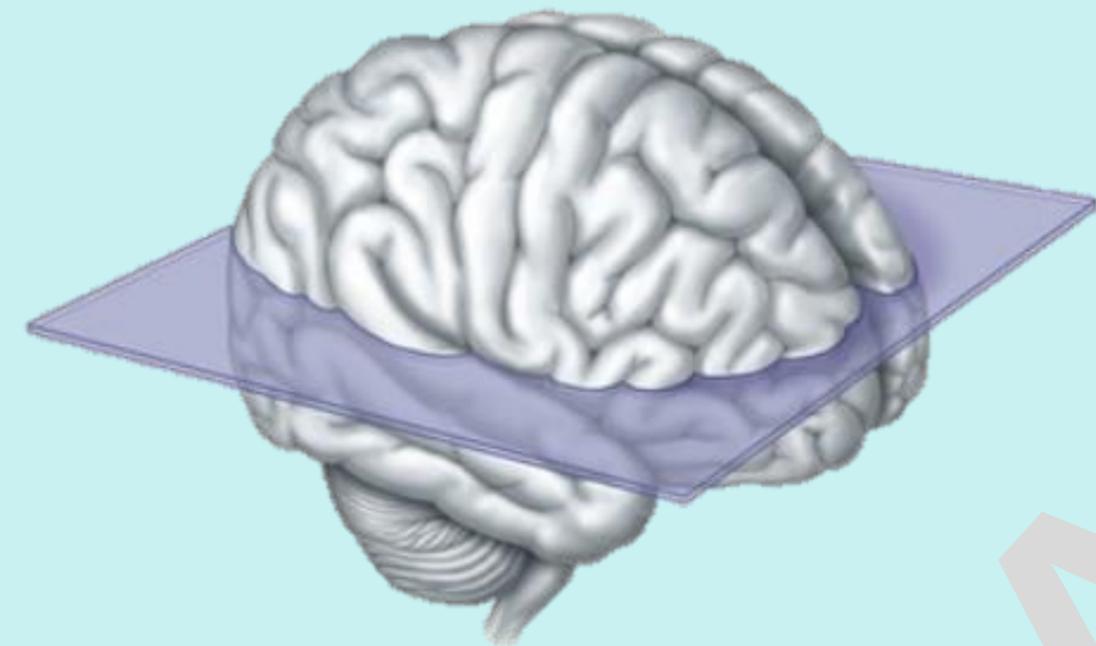

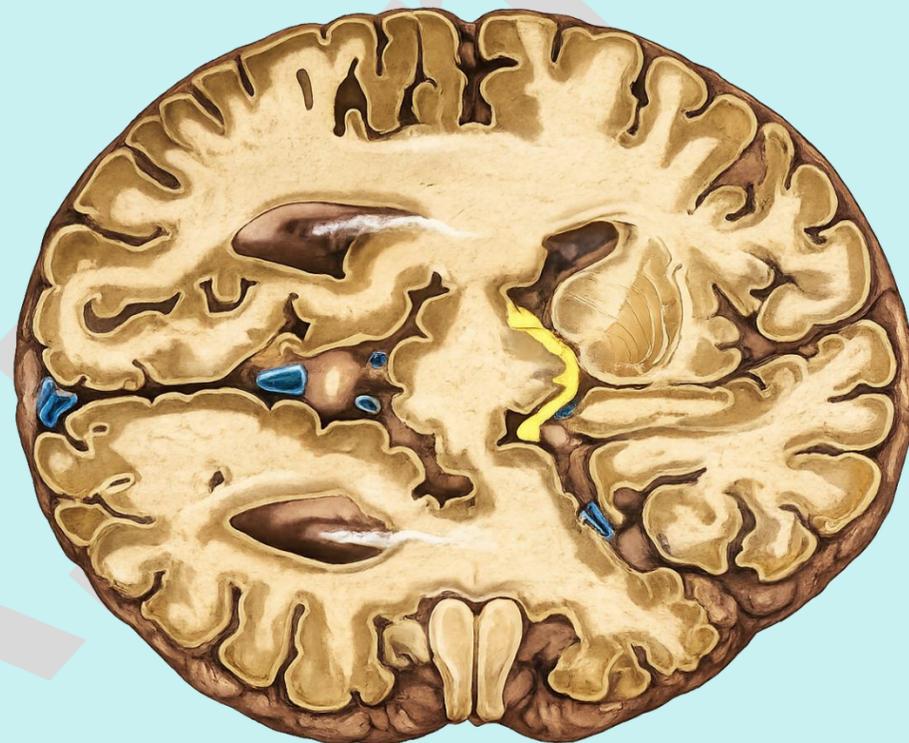

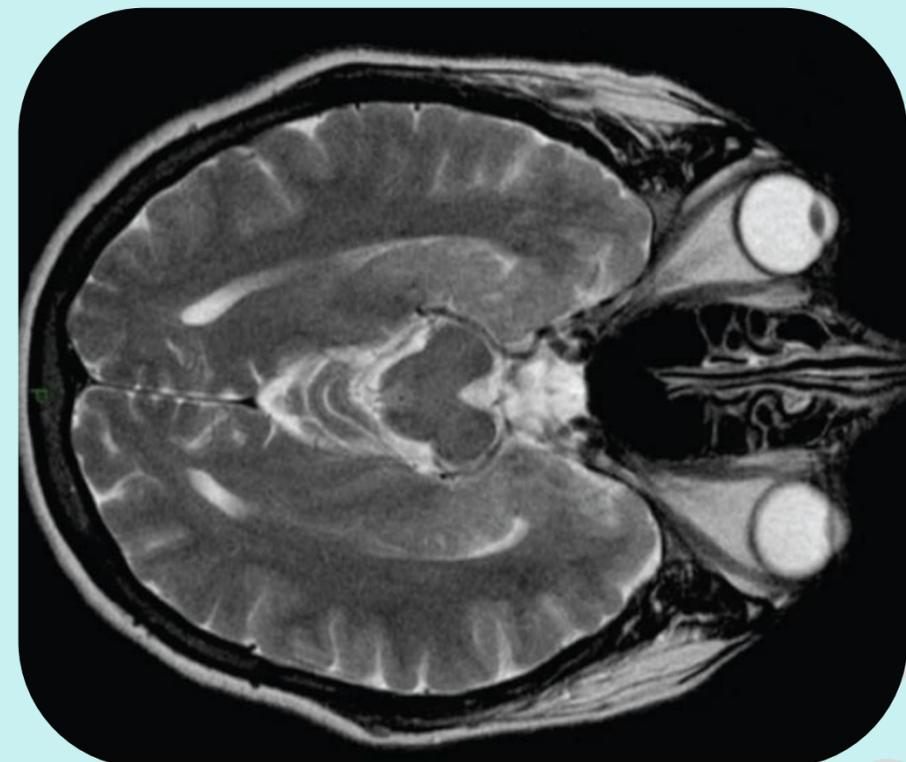

1.3

Directional Terms

➤ Terms used to describe the relationship between body parts and structures relative to each other:

Terms	Definition
Anterior (ventral)	Describes the front or direction toward the front of the body.
Posterior (dorsal)	Describes the back or direction toward the back of the body.

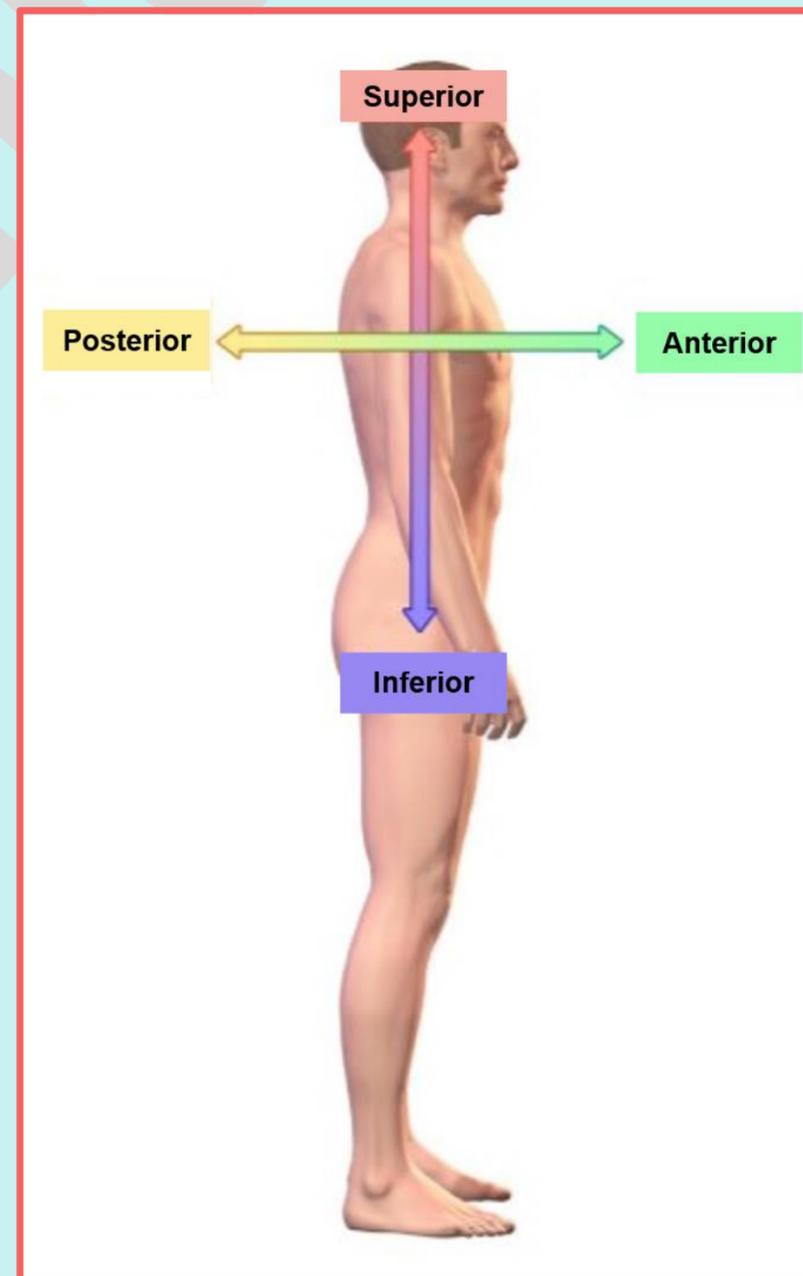

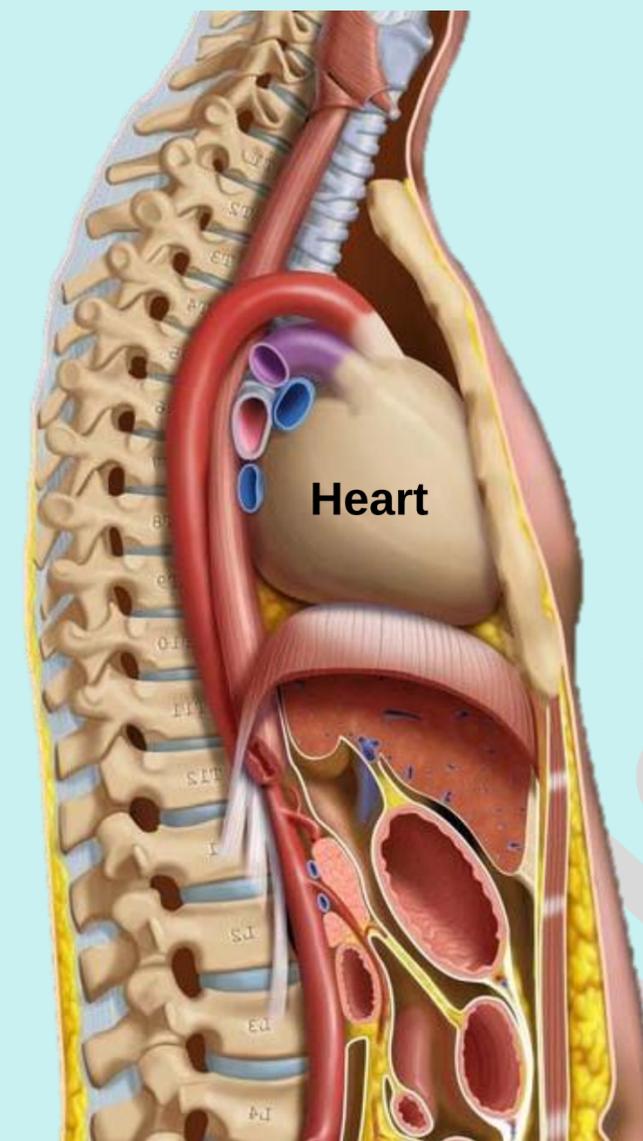

1.3

Directional Terms

➤ Terms used to describe the relationship between body parts and structures relative to each other:

Terms	Definition
Superior (cranial)	Describes a position above or higher than another part.
Inferior (caudal)	Describes a position below or lower than another part.

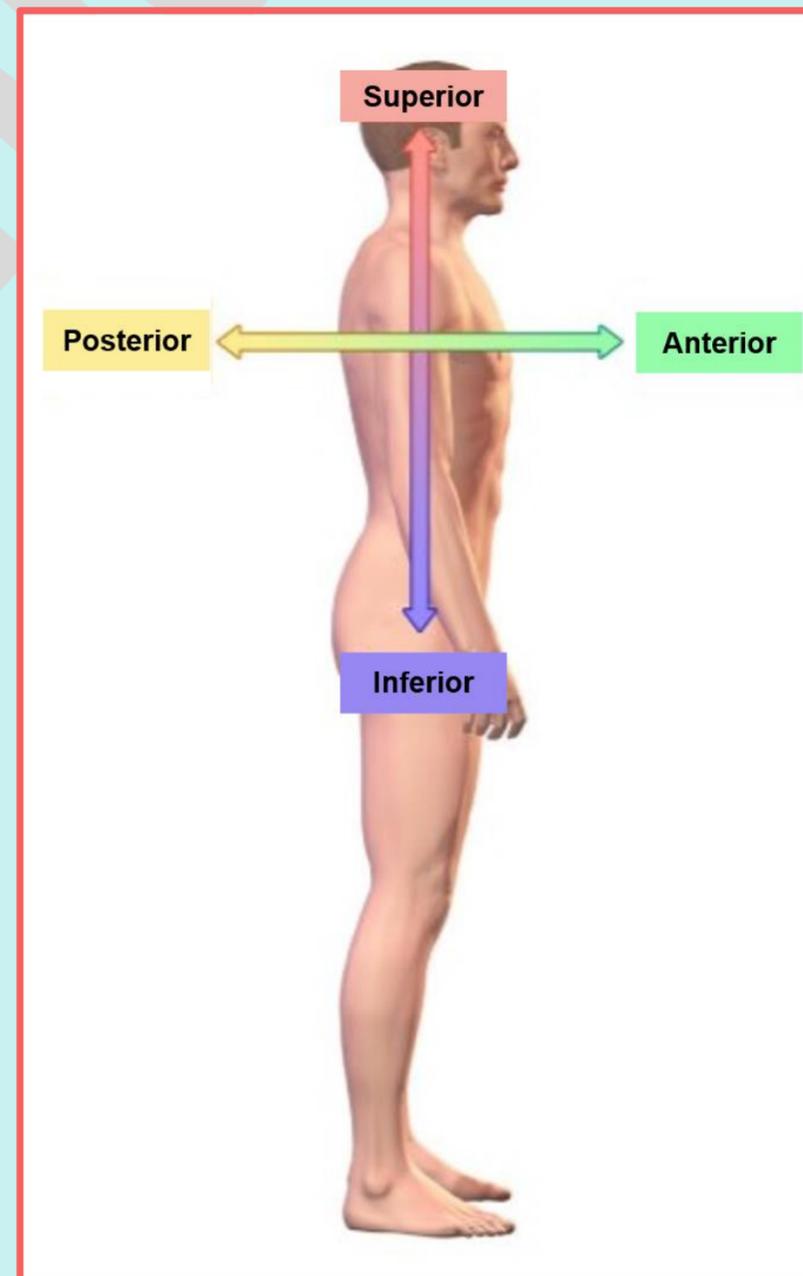

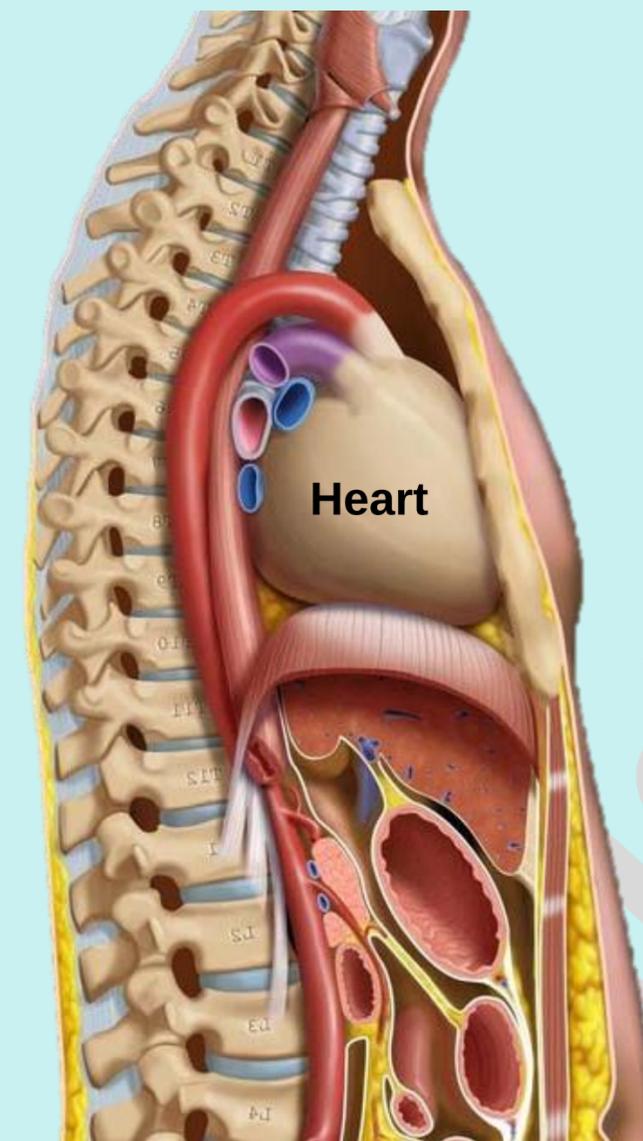

1.3

Directional Terms

➤ Terms used to describe the relationship between body parts and structures relative to each other:

Terms	Definition
Superficial	Describes a position closer to the surface of the body.
Deep	Describes a position farther from the surface of the body.

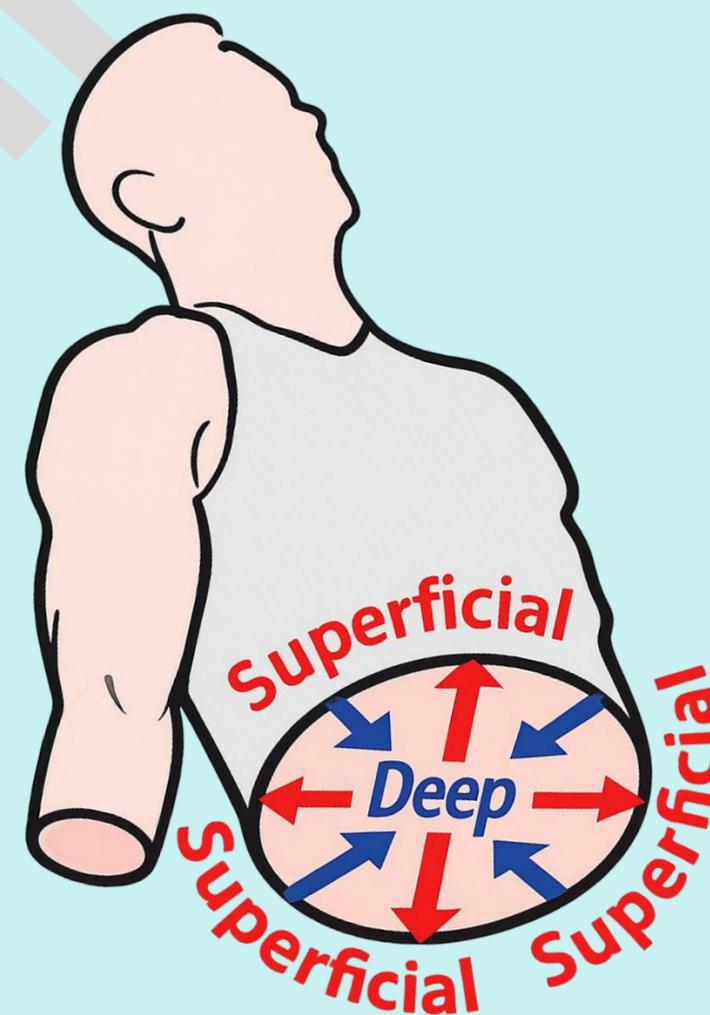

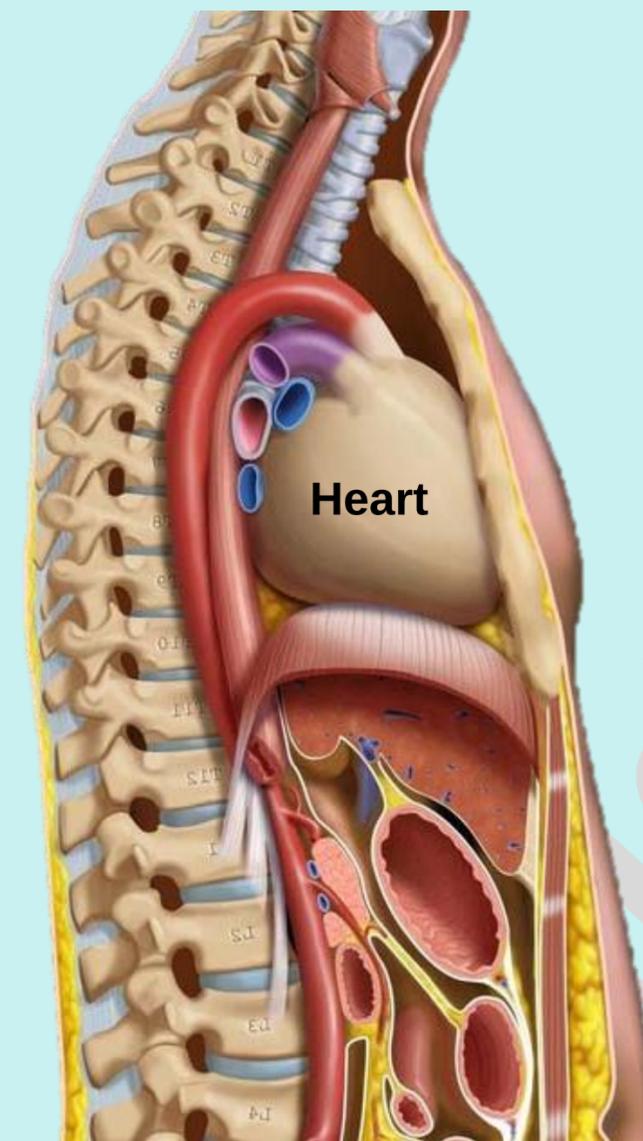

1.3

Directional Terms

➤ Terms used to describe the relationship between body parts and structures relative to each other:

Terms	Definition
Median	Describes a position situated in the midline of the body, along the midsagittal (median) plane
Medial	Describes the side or direction toward the inner side of the body (toward the midline).
Lateral	Describes the side or direction toward the outer side of the body (away from the midline).
Intermediate	Describes a position between medial and lateral

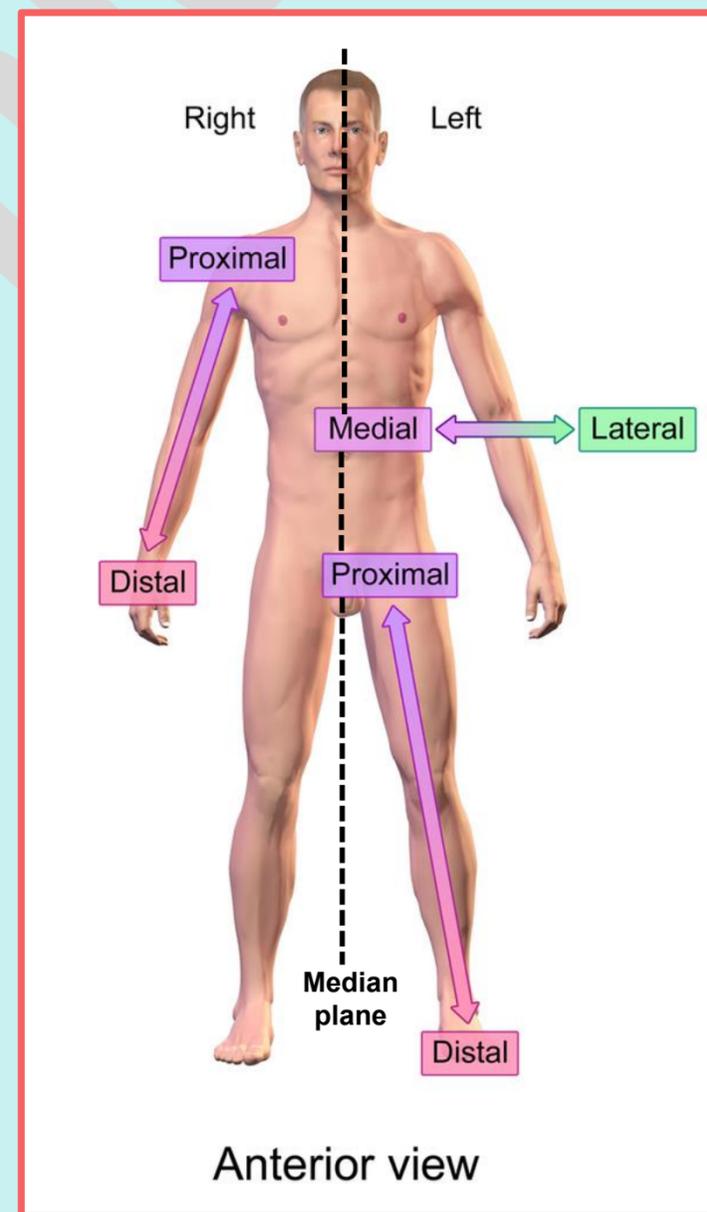

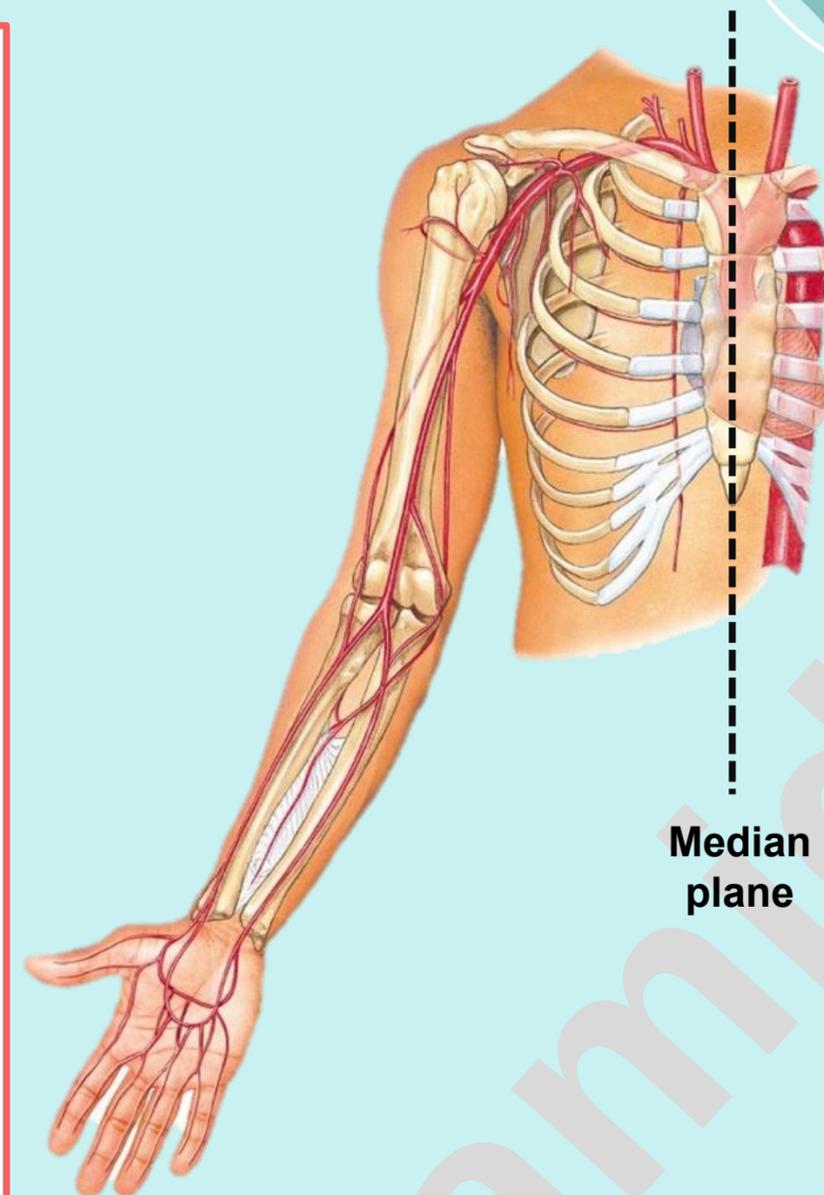

1.3

Directional Terms

➤ Terms used to describe the relationship between body parts and structures relative to each other:

Terms	Definition
Proximal	Describes a position in a limb that is closer to the point of attachment or to the trunk of the body.
Distal	Describes a position in a limb that is farther from the point of attachment or from the trunk of the body.





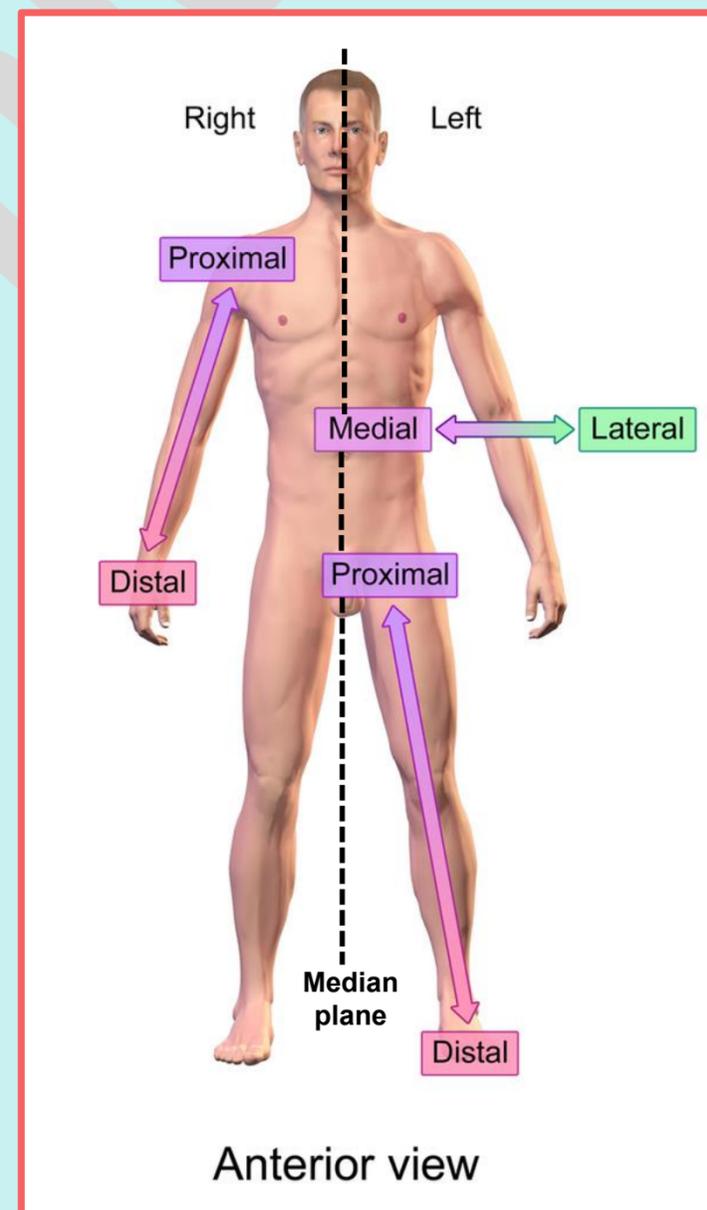

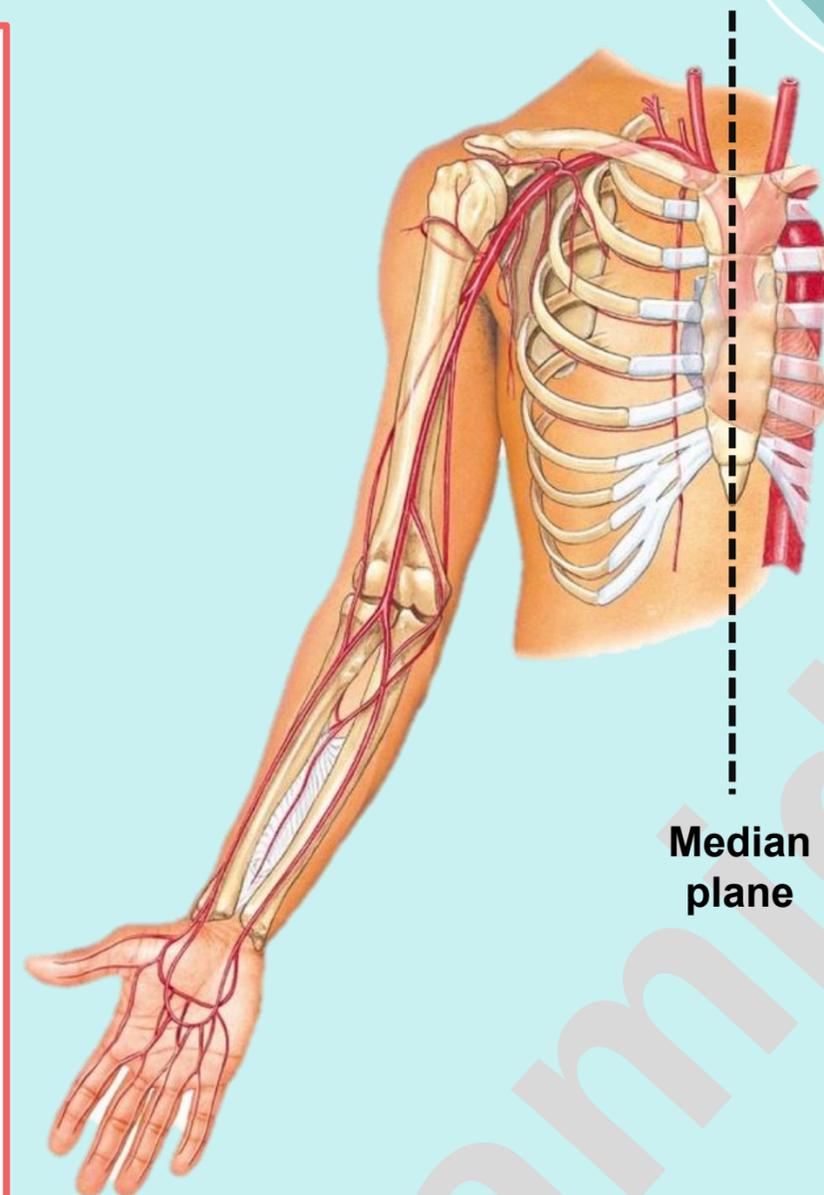

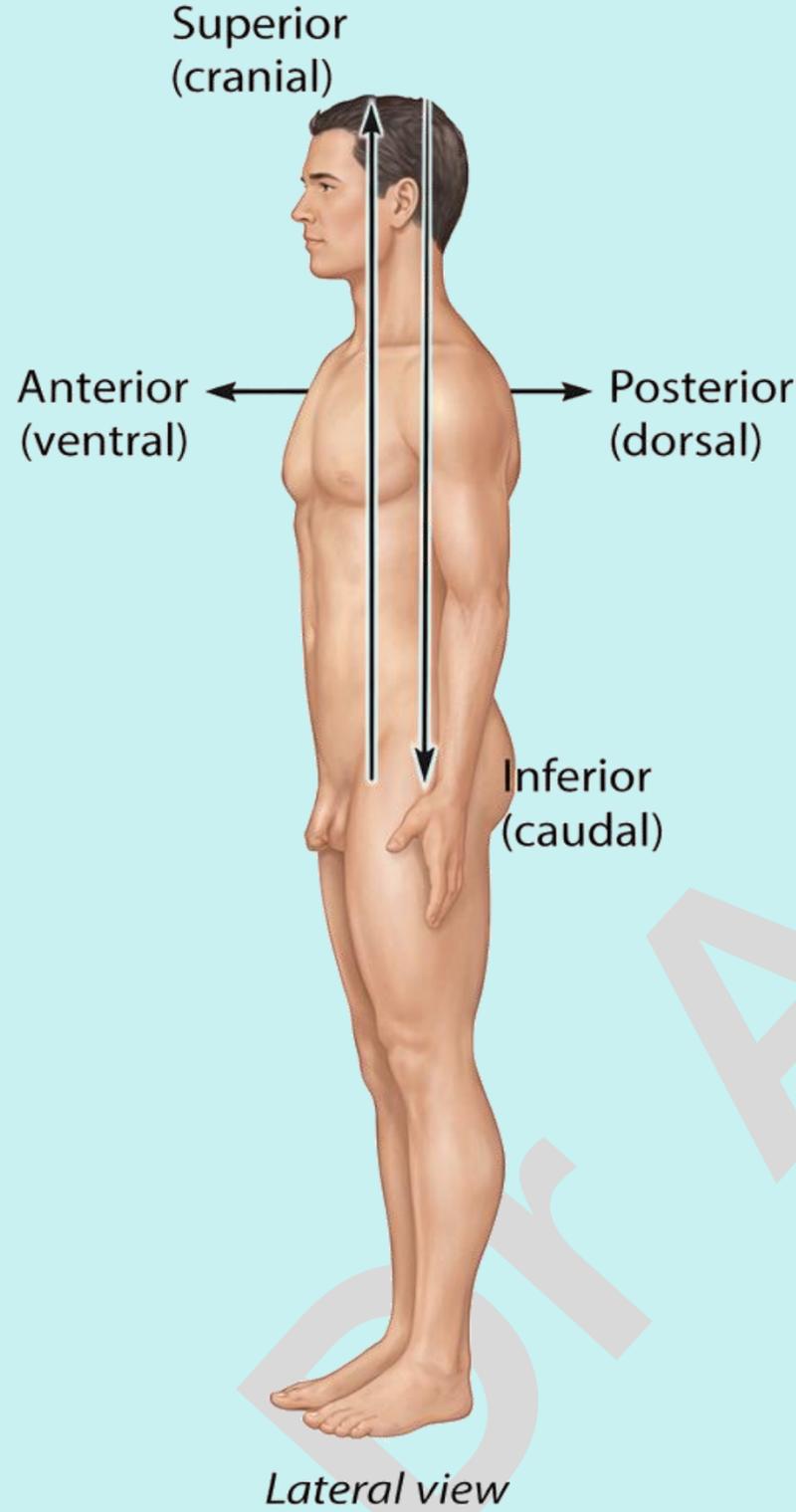

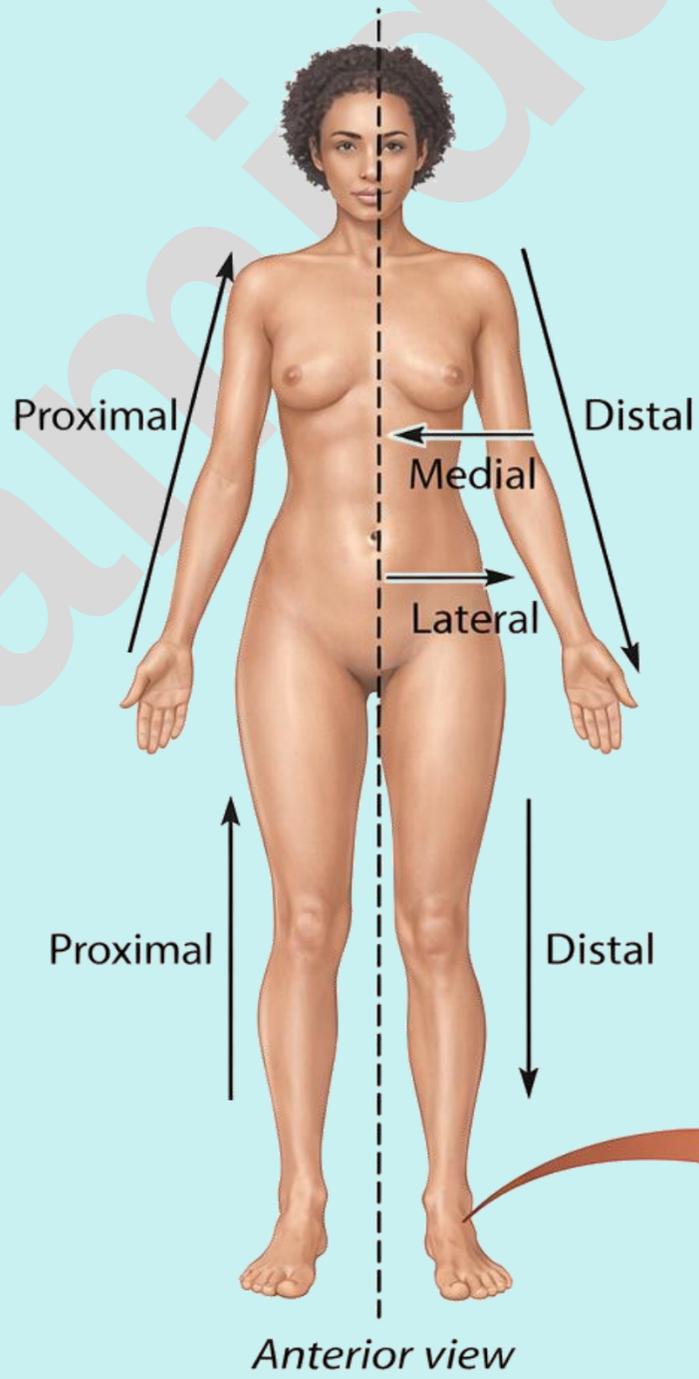

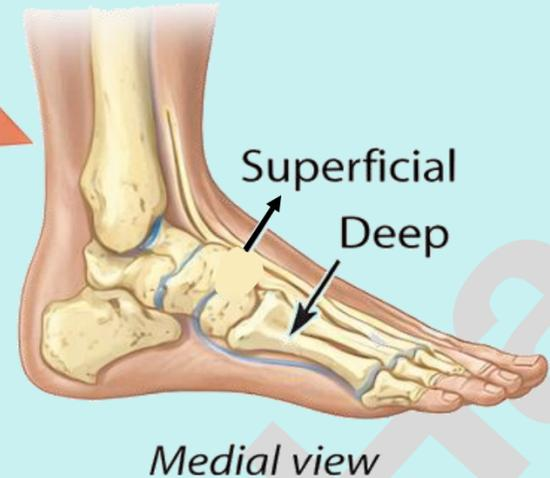

1.4

Body Cavities

➤ Body cavities are spaces filled with organs, nerves, vessels and muscles.

➤ Major body cavities:

1. Cranial Cavity.
2. Spinal Cavity (Vertebral Cavity).
3. Thoracic Cavity.
4. Abdominal Cavity.
5. Pelvic Cavity.

Abdominopelvic
Cavity



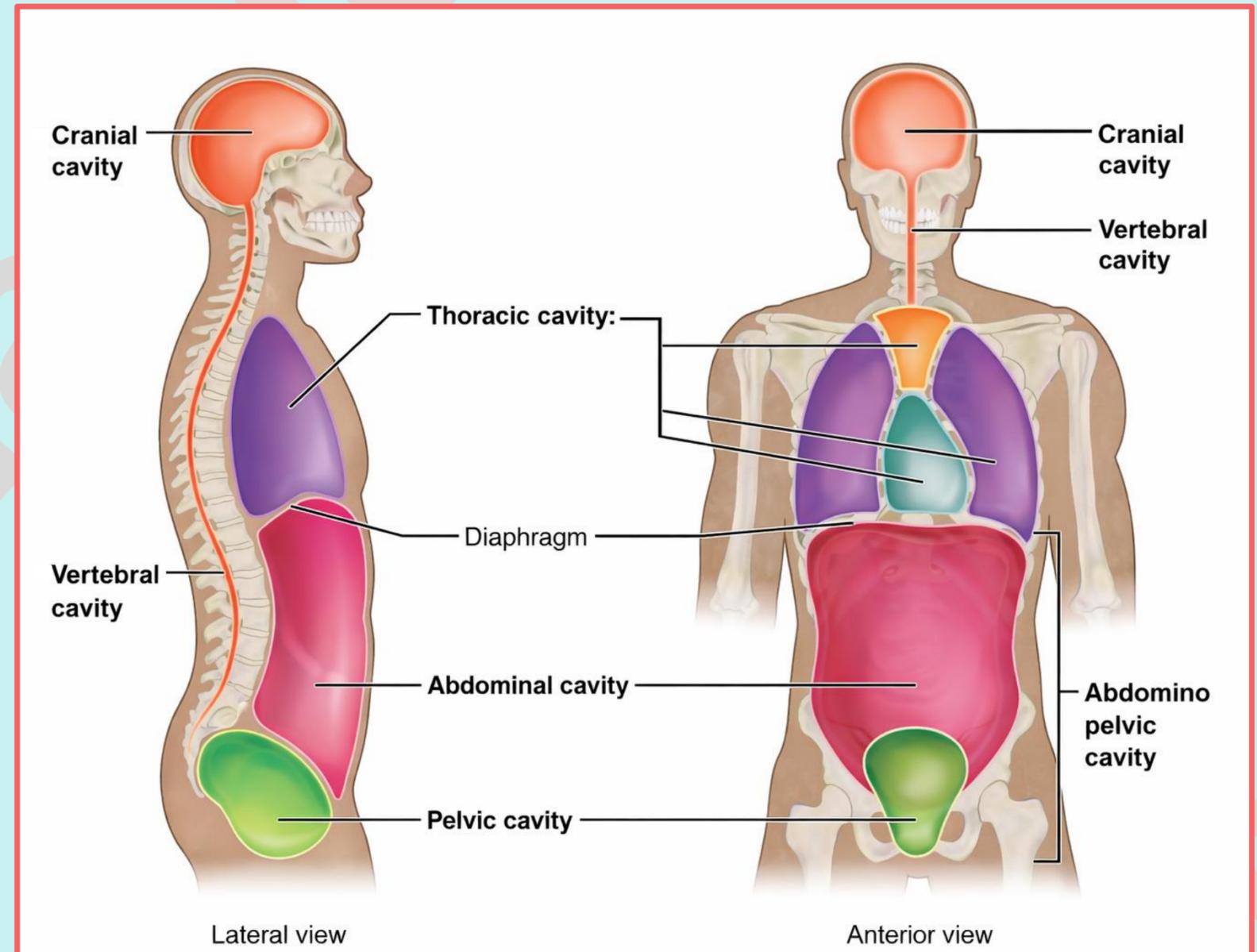

➤ Major body cavities:

1. Cranial Cavity:

- Formed by: **the cranial bones of the skull**
- Contains: **the brain**



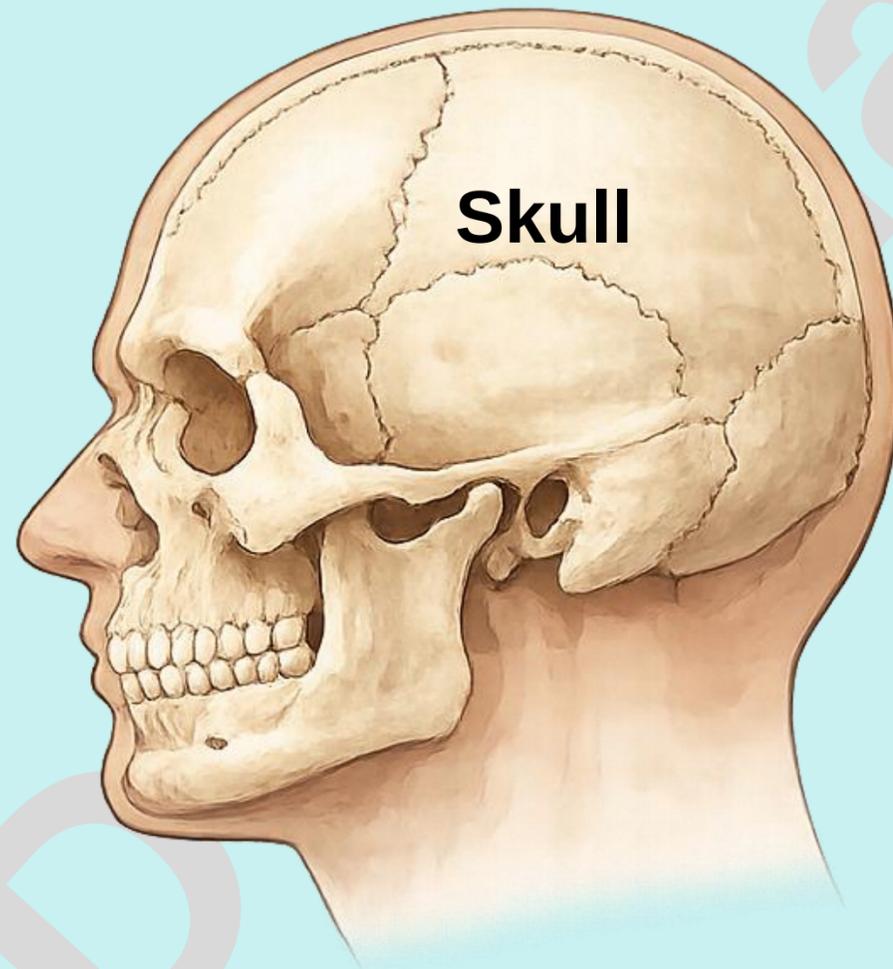

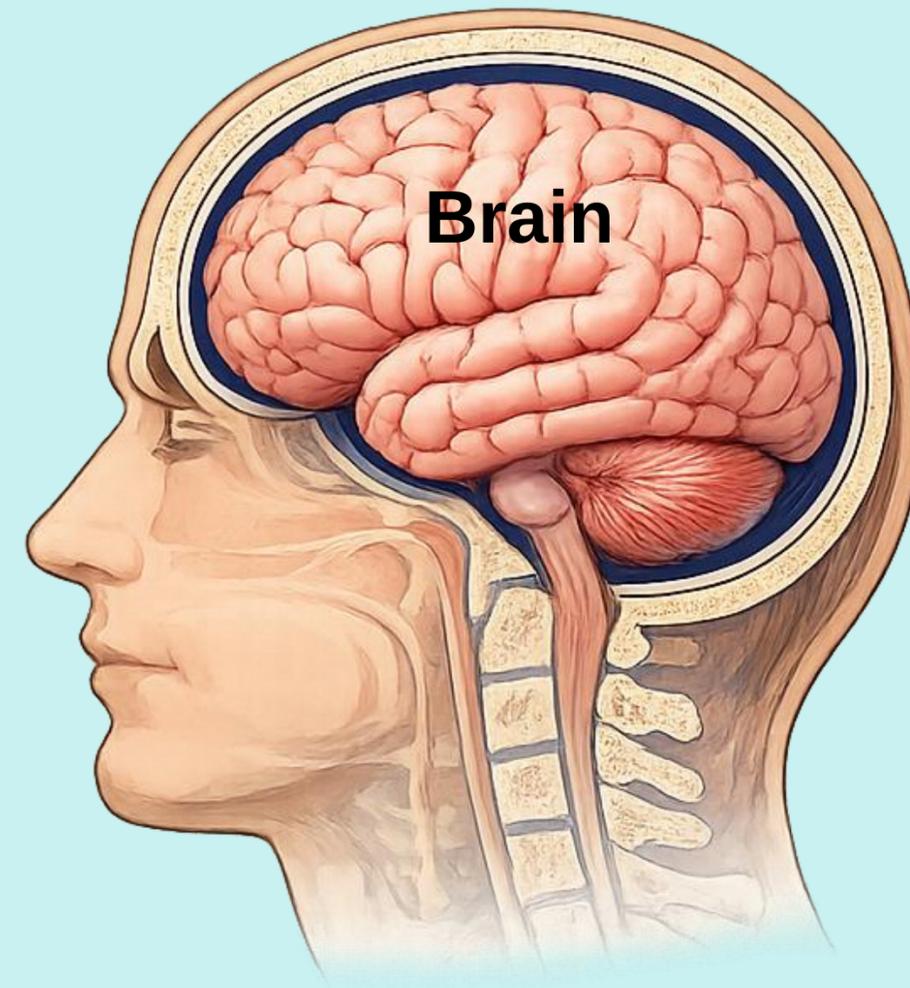

➤ Major body cavities:

2. Spinal Cavity (Vertebral Cavity):

- Formed by: **the vertebral column (vertebrae)**
- Contains: **the spinal cord**



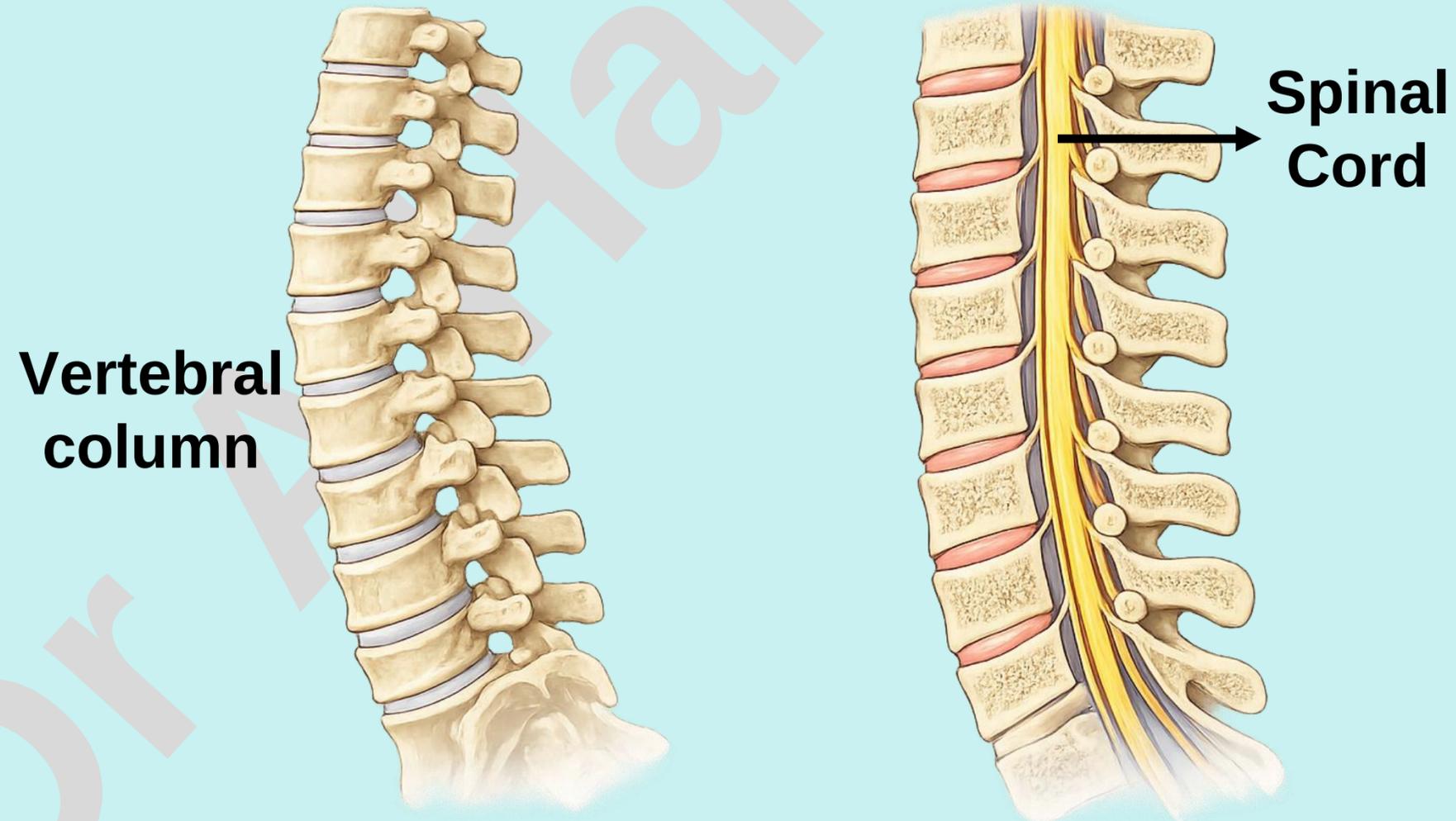

➤ Major body cavities:

3. Thoracic Cavity:

- Formed by: **the ribs, sternum, thoracic vertebrae, and associated thoracic muscles**
- Contains: **the heart and lungs**



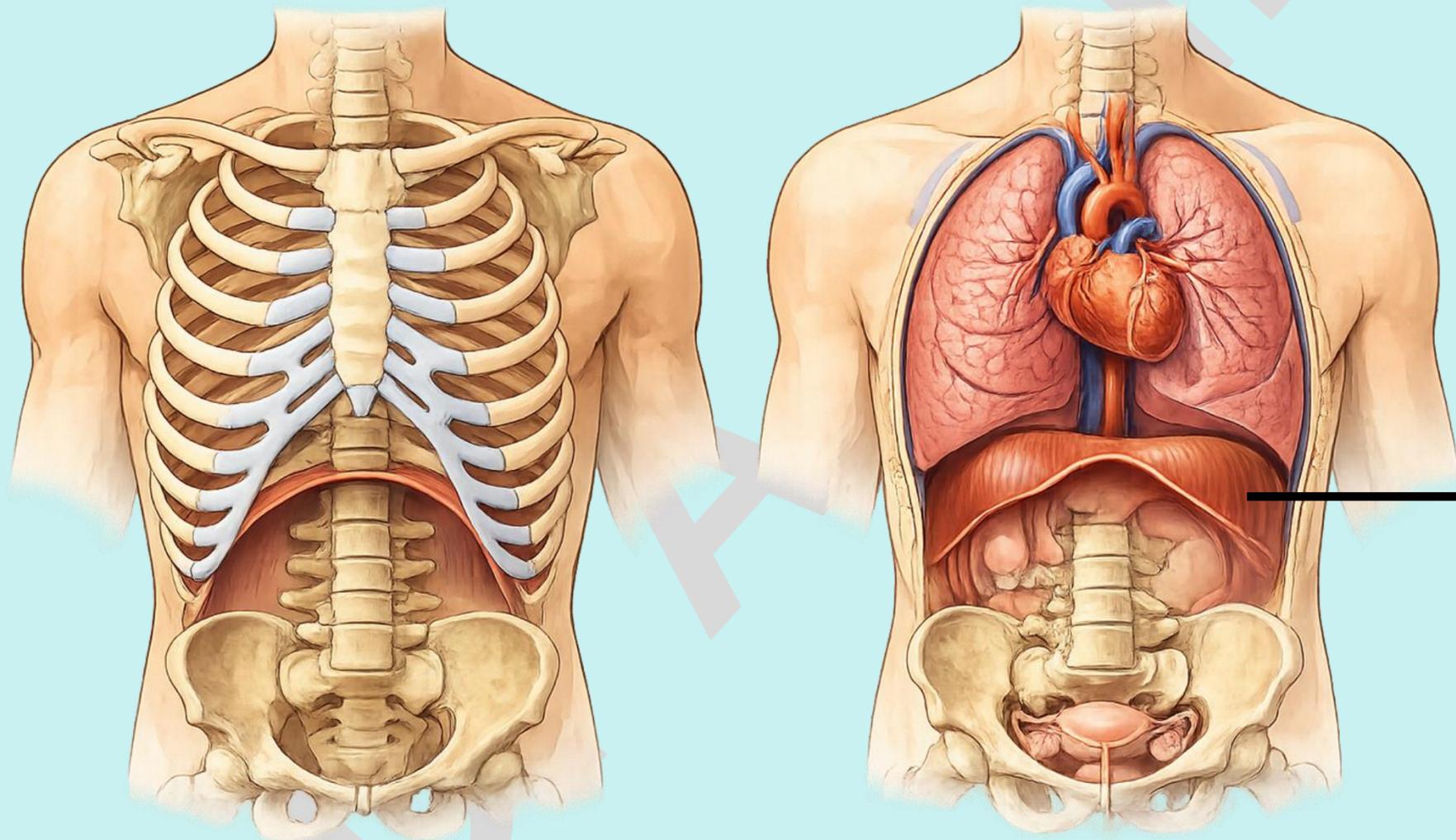

Diaphragm

is a dome-shaped muscle that separates the thoracic cavity from the abdominopelvic cavity

➤ Major body cavities:

4. Abdominopelvic Cavity:

- Formed by: **the abdominal muscular walls and the bones and muscles of the pelvis**



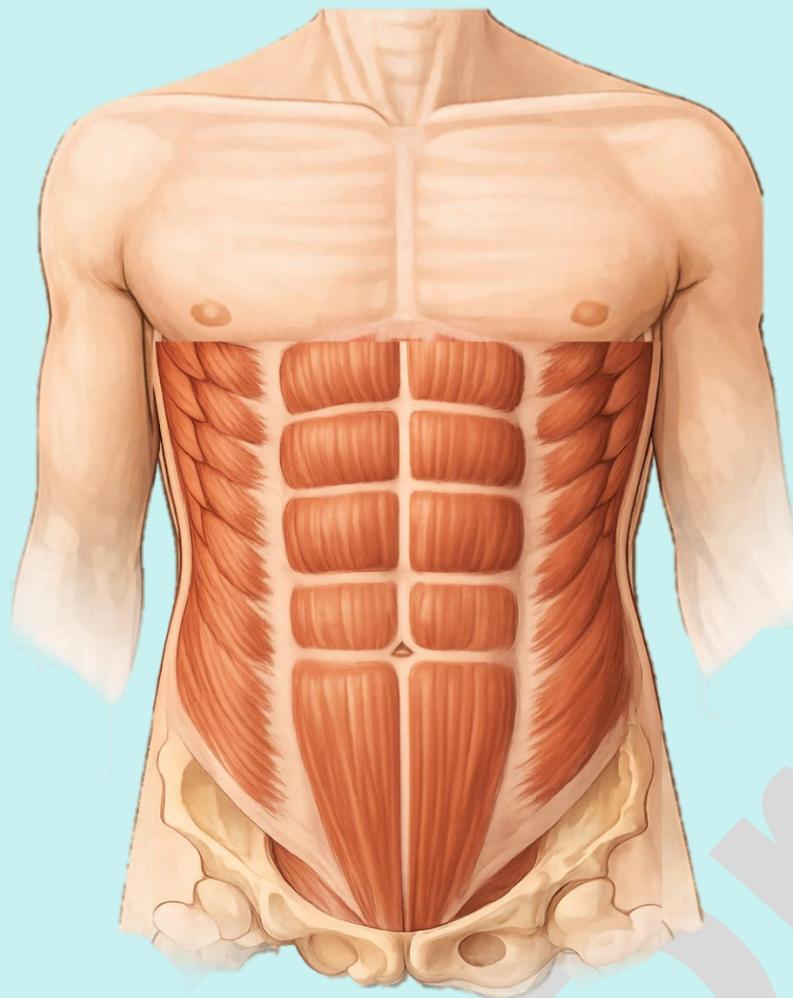

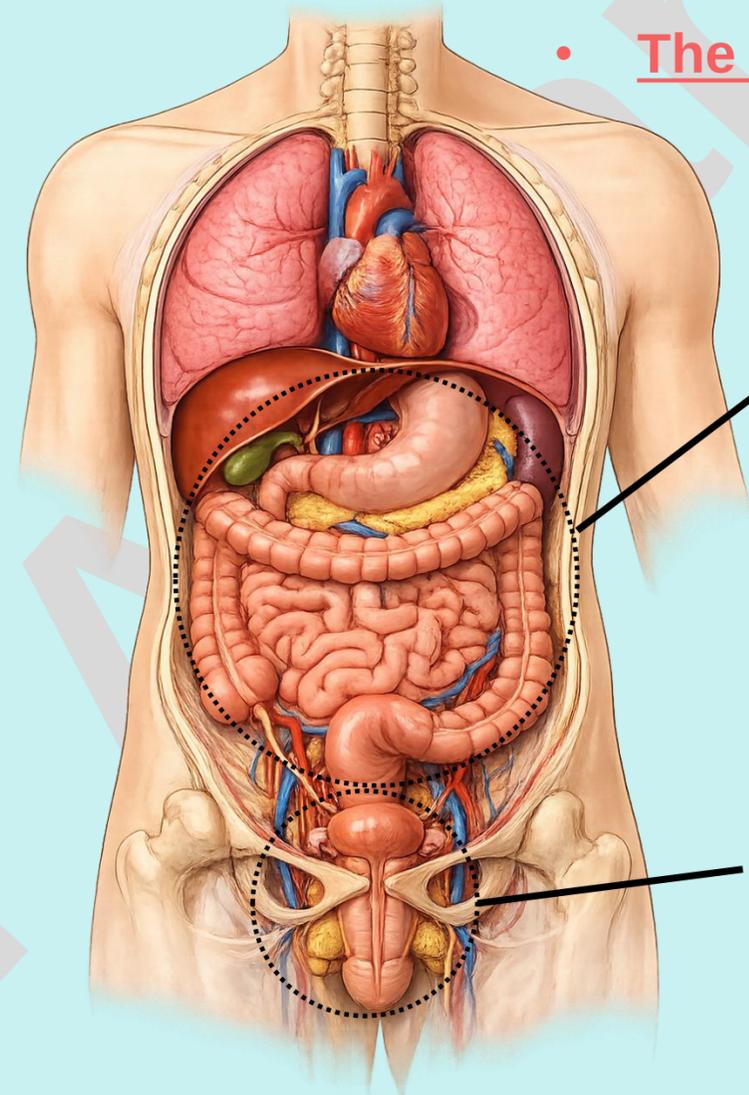

- The abdominopelvic cavity is divided into two regions:

a. Abdominal Cavity (Superior Portion):

Contains: **the stomach, liver, gallbladder, spleen, small intestine, and most of the large intestine.**

b. Pelvic Cavity (Inferior Portion):

Contains: - **the urinary bladder,**
- **portions of the large intestine (e.g., rectum),**
- **internal reproductive organs.**

1.5 Body Cavity Membranes

- Body membranes are thin protective tissue layers that cover organs and line body cavities.
- Major body cavity membranes:

1. Pleura

2. Pericardium

3. Peritoneum

4. Meninges

Serous
Membrane



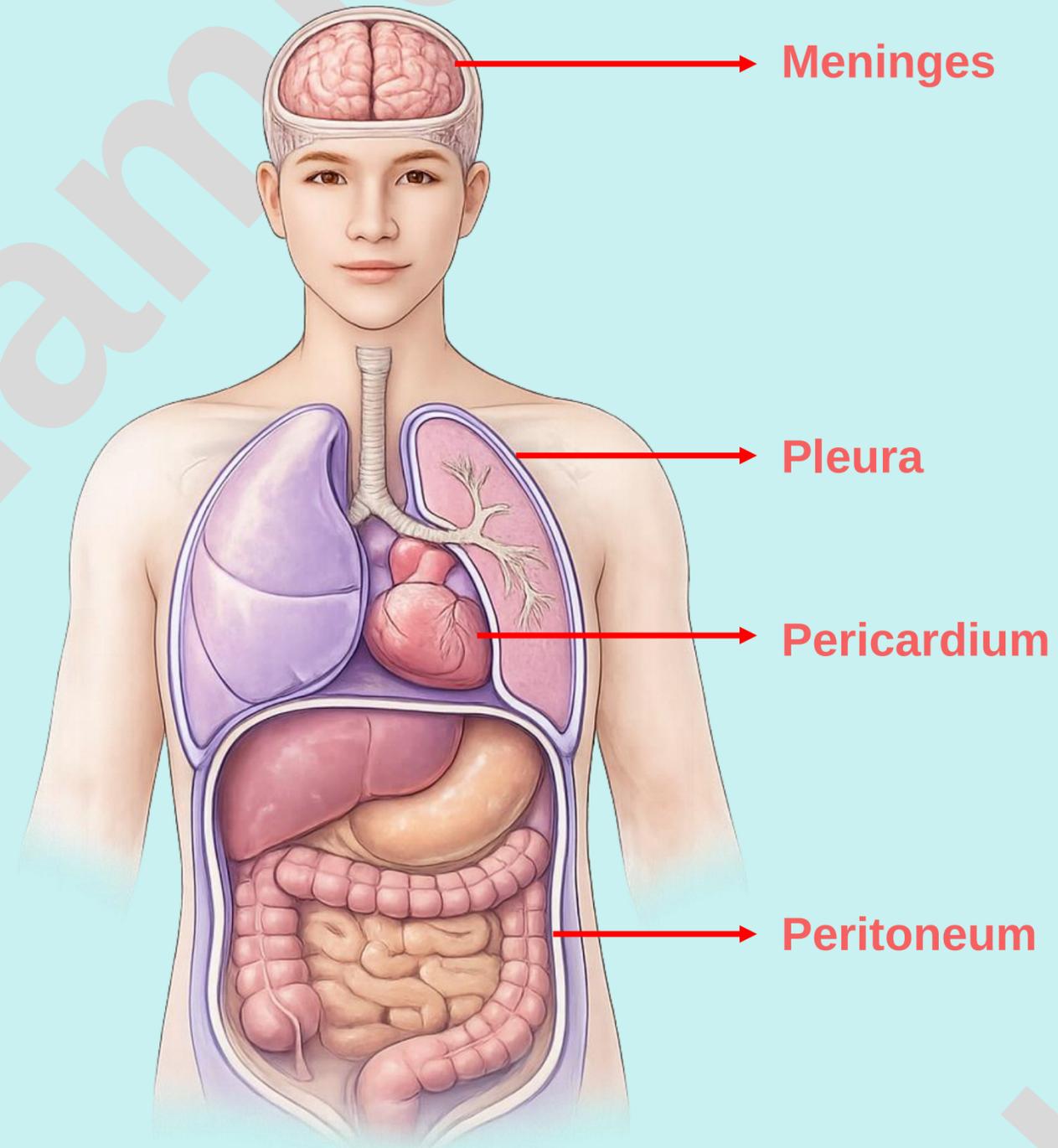

Body Cavity Membranes

➤ Major body cavity membranes:

1. Pleura:
 - Parietal Pleura: lines the thoracic cavity
 - Visceral Pleura: covers the lungs



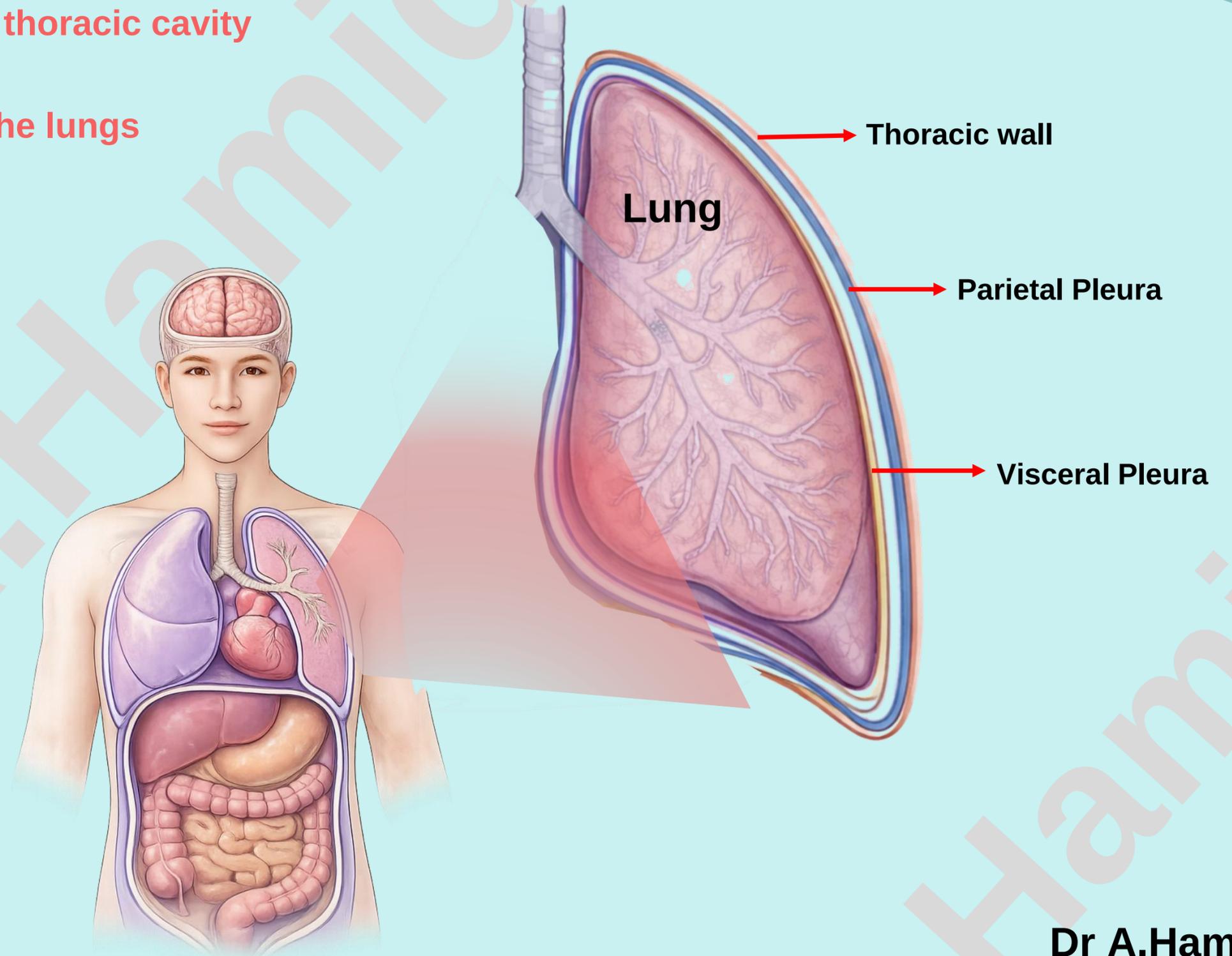

1.5 Body Cavity Membranes

➤ Major body cavity membranes:

- 2. Pericardium:
 - **Fibrous Pericardium**: tough, inelastic, outermost connective tissue layer
 - **Serous Pericardium**
 - **Parietal Pericardium**: lines the Fibrous Pericardium
 - **Visceral Pericardium**: covers the heart



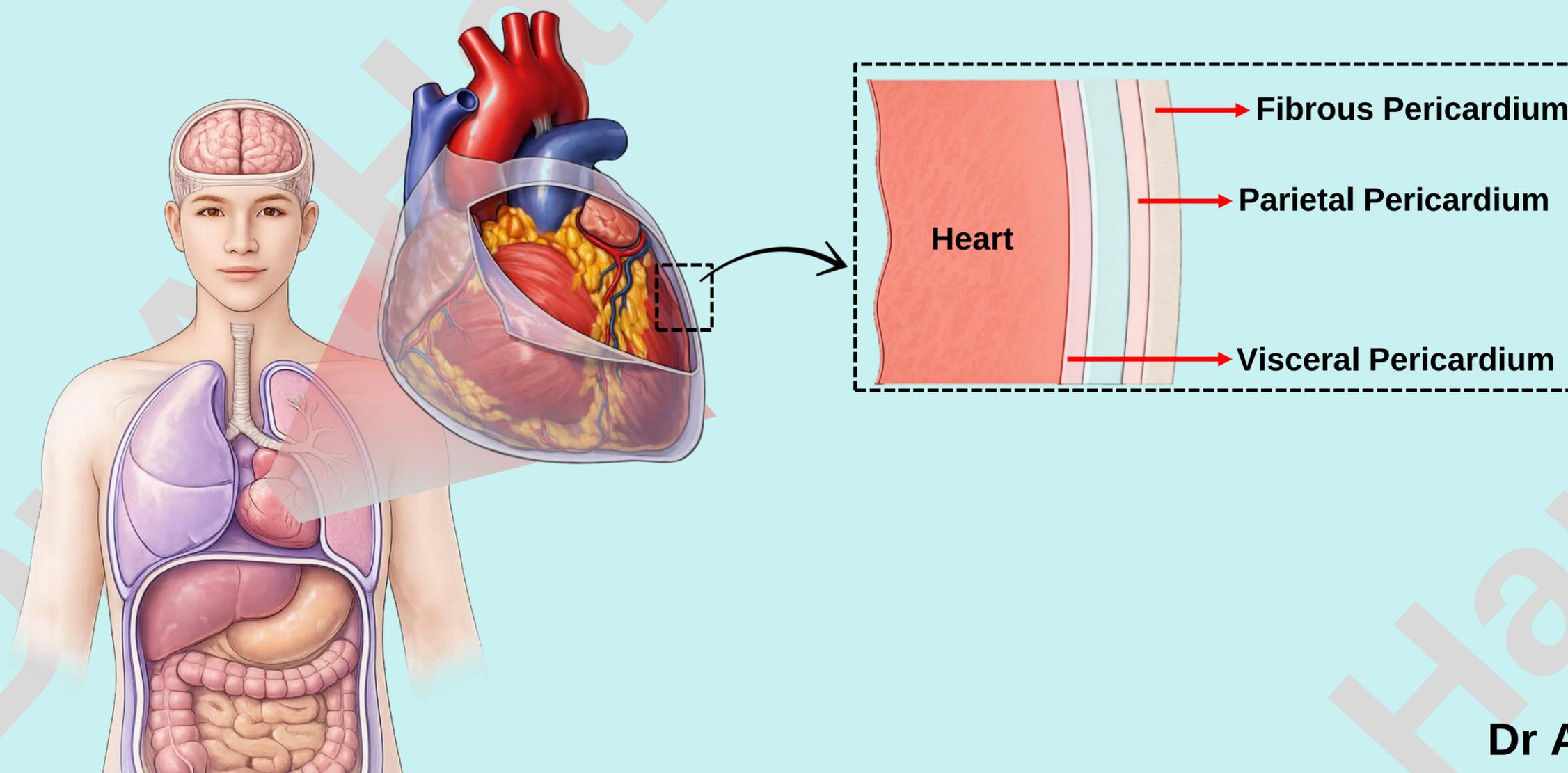

Body Cavity Membranes

➤ Major body cavity membranes:

3. Peritoneum:

➤ **Parietal Peritoneum:** lines the abdominopelvic cavity

➤ **Visceral Peritoneum:** covers the abdominal organs



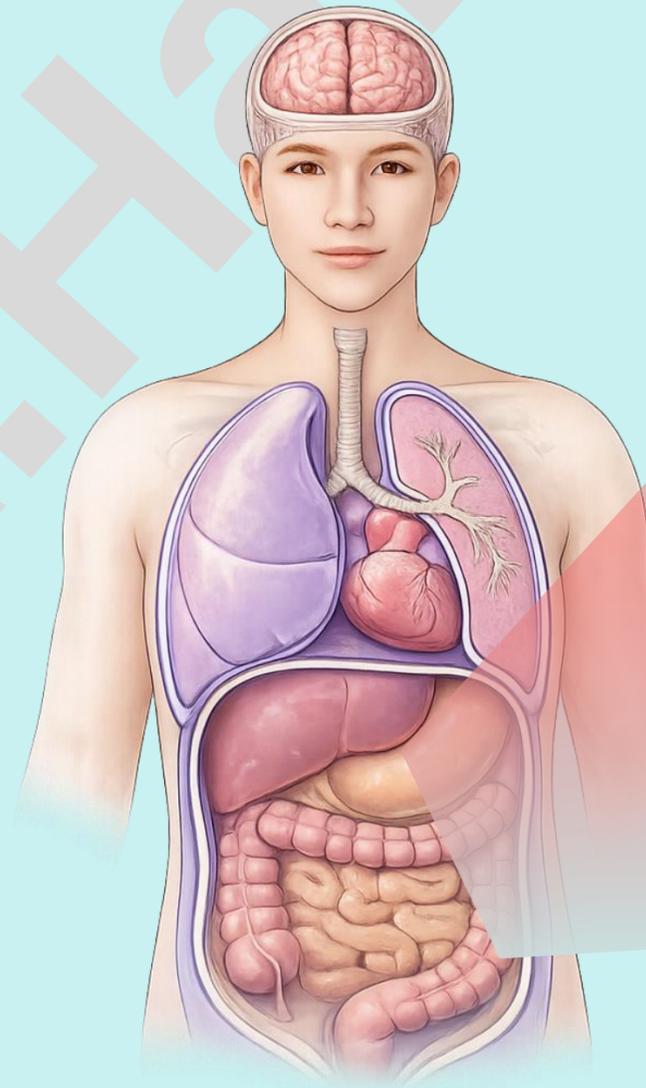

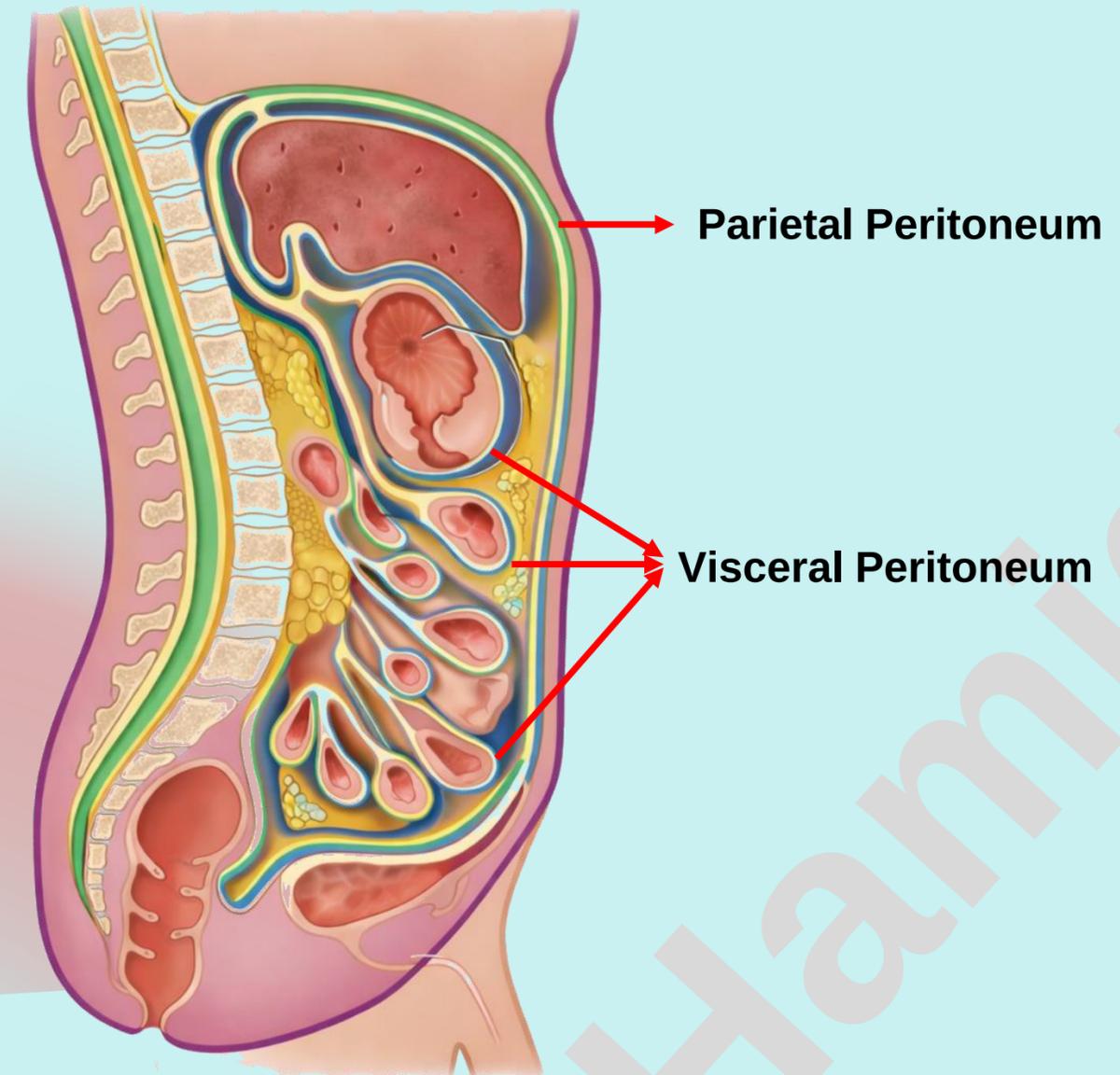

➤ Major body cavity membranes:

4. Meninges:

➤ Dura matter: lines cranial and vertebral cavities

➤ Arachnoid mater: lies beneath the dura mater

➤ Pia matter: covers the brain and spinal cord

